

Evaluation of Xerostomia in Patients with Head and Neck Squamous Cell Carcinoma Treated with Radiotherapy

Aya Hossam Mansy¹, Alsiagy A. Salama², Fatma Gharib Khair-Allah¹, Lamiss Mohamed Abd El-Aziz¹

¹Department of Clinical Oncology and Nuclear Medicine, Faculty of Medicine, Tanta University, Tanta, Egypt ²Department of Diagnostic Radiology, Faculty of Medicine, Tanta University, Tanta, Egypt Email: ahossam38@gmail.com, siagyali33@yahoo.com, dfatma1980@yahoo.com, lamissmohamed2@yahoo.com, lamismohamed@med.tanta.edu.eg

How to cite this paper: Mansy, A.H., Salama, A.A., Khair-Allah, F.G. and El-Aziz, L.M.A. (2020) Evaluation of Xerostomia in Patients with Head and Neck Squamous Cell Carcinoma Treated with Radiotherapy. *Journal of Cancer Therapy*, **11**, 98-114. https://doi.org/10.4236/jct.2020.112009

Received: January 12, 2020 Accepted: February 25, 2020 Published: February 28, 2020

Copyright © 2020 by author(s) and Scientific Research Publishing Inc. This work is licensed under the Creative Commons Attribution-NonCommercial International License (CC BY-NC 4.0). http://creativecommons.org/licenses/by-nc/4.0/

CC 0 S Open Access

Abstract

Background: The sixth most prevalent cancer in the world is head and neck squamous cell carcinoma (HNSCC). In multiple combinations, surgery, radiation and chemotherapy are used in HNC control. As radiation-induced salivary gland damage and xerostomia is one of the most usual and distressing impacts, diffusion-weighted magnetic resonance imaging (DW-MRI) is a promising technique for the assessment of alterations due to radiation therapy. The aim of the study is to evaluate the effect of Chemoradiotherapy either concurrent or sequential/RTH on salivary glands using DW-MRI performed before and after chemoradiotherapy/RTH, correlation between DW-MRI changes and delivered radiation dose to salivary glands, study the acute toxicity of chemoradiotherapy/RTH on salivary glands and assess quality of life for patients with radiation-induced xerostomia. Patients and Methods: This prospective study included 43 patients with Head and Neck squamous cell carcinoma treated with definitive radiotherapy, sequential therapy or concurrent chemoradiotherapy at Clinical Oncology and Nuclear Medicine Department, MRI diffusion scans were done at Diagnostic Radiology Department Tanta University Hospitals throughout the period from May 2016 to May 2019. DW-MRI performed before and after RTH. For patients receiving CCRTH, DW sequence will be performed before starting RTH and 2 - 3 months post-RTH once at rest and then repeated continuously during salivary stimulation by ascorbic acid. In case of induction chemotherapy, DW-MRI was done before and after induction and 2 - 3 months post-RTH. Results: In all time periods, ADC values were lower for the PG than the SMG. ADC change of PGs was higher in hypopharyngeal carcinoma, while ADC change of SMGs

were higher in oropharyngeal carcinoma. ADC change in PGs & SMGs was higher in advanced stage. **Conclusion:** To assess the radiation-induced xerostomia, DW-MRI can be used as non-invasive tool. Xerostomia questionnaire is helpful instrument for evaluating of quality of life for patients with radiation-induced xerostomia. There was a significant correlation between xerostomia and quality of life.

Keywords

Xerostomia, Diffusion-Weighted MRI, Radiotherapy, Toxicity

1. Background

Squamous cell carcinoma of the head and neck (HNSCC) is the world's sixth most common cancer [1].

For early stage HNSCC, patient achieved complete response when either treated with either surgery or radiotherapy. While, locally advanced HNSCC requires aggressive multimodality therapy incorporating local and systemic therapy with either chemotherapy and/or targeted therapy [2].

Although many patients are being cured of their disease, a significant percentage of survivors are suffering from the adverse effects associated with treatment. Head and neck cancer and its treatment may affect the quality of life related to disease specific health (e.g., salivary and swallowing functions) [3].

Damage to the salivary gland and xerostomia caused by radiation is one of the most prevalent and distressing adverse effects. xerostomia is probably caused by several pronounced variables, such as radiation dose distribution, demographics, tumors and variables linked to treatment [4].

The extent of the dysfunction is associated with the dose and the volume of salivary tissue irradiated [5].

Minimal dysfunction of the gland can be noted at mean doses of 10 to 15 Gy and mean doses of >40 Gy to the parotid can lead to a decrease in function of 75 percent, the dysfunction at doses >54 Gy is regarded irreversible [6].

It is of great importance to early detect and prevent xerostomia. Thus far, salivary gland scintigraphy (SGS) and quantitative salivary flow rate measurements have been the cornerstone of evaluating salivary gland function in HNC patients SGS has been shown to be viable for anticipating salivary gland function after radiation therapy (RTH), but the usefulness of this method of measurement is restricted by its invasiveness and the radiation exposure associated with it [7].

In patients with HNSCC, a diffusion-weighted MRI (DWI) is frequently done. Even during the early phases of the disease, the parameters of the apparent diffusion coefficient (ADC) may represent tissue microstructures or path physiological circumstances. Certainly, the ADC values could represent salivary gland function and xerostomia following RTH [8].

2. Aim

Study the effect of chemoradiotherapy either concurrent or sequential/RTH on salivary glands using DW-MRI performed before and after chemoradiotherapy/RTH, correlation between DW-MRI changes and delivered radiation dose to salivary glands, study the acute toxicity of chemoradiotherapy/RTH on salivary glands and assess quality of life for patients with radiation induced xerostomia.

3. Patients and Methods

This prospective study included 43 patients with Head and Neck squamous cell carcinoma treated with definitive radiotherapy, sequential therapy or concurrent chemoradiotherapy at Clinical Oncology and Nuclear Medicine Department, MRI diffusion scans were done at Diagnostic Radiology Department, throughout the period from May 2016 to May 2019.

Inclusion criteria: Patients with early or locally advanced HNSCC staged according TNM 8th edition [9] aged more than 18 years old of ECOG performance status 0 - 2 with adequate hematological tests, renal and hepatic functions.

Exclusion criteria: Patient with clinical hearing loss, cardiac dysfunction, systemic disease of salivary glands, other comorbidities & uncooperative patients.

Pre-treatment evaluation for all patients was done including: Complete history, clinical examination, routine laboratory investigations, radiological imaging tumor pathology and staging and Pre-treatment dental care.

Forty three patients were evaluated for xerostomia using DW-MRI, fifteen patients with early glottic scc received definitive RTH (60 - 66 Gy), while patients with locally advanced scc divided into 9 patients received sequential therapy and 19 patients received CCRTH.

Patients with glottic laryngeal SCC received 60 - 66 Gy, 2 Gy/fraction while patients with locally advanced laryngeal, hypopharyngeal and oropharyngeal SCC received radiotherapy in dose of 70 Gy in 35 fractions over 7 weeks with sequential therapy or CCRTH.

All patients had a contrast enhanced planning computed tomography (CT) scan (2.5 mm slice thickness) in an immobilization thermoplastic mask. Patient set-up supine and head position was hyperextended, clinically palpable LNs were outlined with metallic wire and in cases of oral cavity a tongue blade used to depress the tongue.

Treatment was performed using the Eclipse treatment planning system (Varian Medical Systems). Closed high speed MRI machine (General electric SIGNA) 1.5 TESLA. Dynamic contrast MRI was done by two dimensional fast spoiled gradient recalled echo with fat suppression in T1WI (TR 4.3 ms, TE 1.3 ms). MRI DW-MRI performed in 20 patients with HNC before and after RTH. For patients receiving CCRTH, DW sequence will be performed before starting RTH and 2 - 3 months post-RTH once at rest and then repeated continuously during salivary stimulation by ascorbic acid. In case of induction chemotherapy, DW-MRI was done before and after induction and 2 - 3 months post-RTH. Ten spherical regions of interest 7 mm in diameter (ROIs) defined for each patient on the planning CT scan: three in each PG (upper part, lower part and deep part) and two in each SMG (anterior and posterior). For each patient ADC values for both PG and SMG calculated.

For all examinations, a spine and neck coil head coil combined with a phased array was used. TR/TE = 5000/105 ms, in-plane pixel size = 2×2 mm, and b values = 0, 500 and 1000 s/mm² (three averages) were echo planar images parameters.

4. Patient Assessment

4.1. Assessment of Common Toxicity

Any adverse events were recorded. Chemotherapy toxicity grading was based on the common terminology criteria for adverse event ((NCI-CTC 5.0) [10]. acute and late toxicity criteria of the Radiation Therapy Oncology Group (RTOG) were used for grading radiotherapy toxicity [11].

4.2. Assessment of Quality of Life Related Xerostomia

Quality of life related xerostomia was based on (XQ of University of Michigan & QoL questionnaire by Dirix *et al.* [12].

4.3. Statistical Analysis

IBM SPSS Statistics software package version 21 was used for data analysis. Quantitative data was expressed using range, mean and standard deviation while Qualitative data was expressed in frequency and percent. Qualitative data was analyzed using Monte Carlo test. p-value was assumed to be significant at 0.05 [13].

5. Results

Age ranged from 40 to 70 years with mean age was 56 years with SD + 9.2, 50% were males and 48.8% were smokers.

Most patients were locally advanced SCC (65%) while (35%) were early stage. Twenty six patients presented with laryngeal carcinoma (60.5%) from whom fifteen patients were glottic & eleven patients were supraglottic, while 23.3% presented with oropharyngeal carcinoma and 13.2% presented with hypopharyngeal carcinoma. Most patients were of performance 0/1. Patients' characteristics were shown in **Table 1**.

There was significant increase in ADC values for parotid glands post RTH post stimulation and this was also significant in pre-stimulation as shown in Table 2 & as regard submandibular glands, it was also the same as shown in Table 3 and Figure 1 & Figure 2.

As regard sequential group, there was an increase of ADC value post stimulation post-CTH for all ROI of parotid gland, but this increase was not significant

Item	Number %
Gender	
Male	21 (48.8%)
Female	22 (51.2%)
Age	
Range (years)	40 - 70
Mean ± SD	55.9 ± 9.2
Smoking	
Yes	21 (48.8%)
No	22 (51.2%)
Performance status	
0/1	28 (65.1%)
2	15 (34.9%)
Sites	
Larynx	26 (60.5%)
Oropharynx	10 (23.3%)
Hypopharynx	7 (16.2%)
Subsites	
Glottic	15 (34.9%)
Supraglottic	11 (25.6%)
Tongue	11 (25.6%)
Post cricoid	6 (13.9%)
Tumor size	
T1	0 (0%)
T2	21 (48.8%)
Т3	17 (39.6%)
Τ4	5 (11.6%)
Lymph nodes	
N0	15 (34.9%)
N1	15 (34.9%)
N2	9 (20.9%)
N3	4 (9%.3)
Stage	
II	15 (34.9%)
III	9 (20.9%)
Iva&b	19 (44.1%)
Treatment modalities	
Definitive radiotherapy	15 (34.9%)
Induction chemotherapy followed by CCRTH	9 (20.9%)
CCRTH	19 (44.1%)

Table 1. Socio-demographic and clinical characteristics of 43 patients with HNSCC.

except for LT lower lobe as shown in **Table 4** & as regard SMG, it was the same but the increase was not significant as shown in **Table 5**.

Mean RTH doses delivered to RT & LT parotid were 34.67 Gy & 34 Gy rspectively while mean doses delivered to RT & LT SMG were 41 Gy & 40 Gy respectively as shown in **Table 6**.

Parotid gland		ADC pre oost Stimu				ADC post post Stim			r	Γ-test
-	Ν	Mean	±	SD	N	Mean	±	SD	t	p-value
RT Upper lobe	43	75.55	±	6.92	43	88.15	±	10.41	4.506	< 0.001*
RT Lower lobe	43	85.40	±	7.73	43	101.65	±	12.36	4.987	< 0.001*
RT Deep lobe	43	84.35	±	8.39	43	99.40	±	10.74	4.938	< 0.001*
LT Upper lobe	43	74.65	±	7.65	43	91.50	±	8.30	6.675	<0.001**
LT Lower lobe	43	86.15	±	6.43	43	104.30	±	13.24	5.514	< 0.001*
LT Deep lobe	43	85.15	±	8.42	43	102.05	±	11.18	5.399	< 0.001*

Table 2. Post-stimulation ADC values for PGs in pre & post radiotherapy.

*Statistical significant.

Table 3. Post-stimulation ADC values for SMGs in pre & post radiotherapy.

Sub mandibular	ADC pre RTH post Stimulation				ADC Pos Post Stim	T-test				
gland	Ν	Mean	±	SD	Ν	Mean	±	SD	t	p-value
RT Anterior lobe	43	95.35	±	10.22	43	114.95	±	11.66	5.652	< 0.001*
RT Posterior lobe	43	96.10	±	12.05	43	115.75	±	8.99	5.846	< 0.001*
LT Anterior lobe	43	96.60	±	10.73	43	119.05	±	9.46	7.021	<0.001*
LT Posterior lobe	43	97.30	±	11.33	43	118.40	±	9.45	6.395	< 0.001*

*Statistical significant.

Table 4. Post-stimulation ADC values for PGs in pre-RTH & pre-chemotherapy.

Parotid gland]	AD Pre cheme Post stim	other	17		AI Pre I Post stir		ion	T	-test
	Ν	Mean	±	SD	Ν	Mean	±	SD	t	p-value
RT Upper lobe	9	70.38	±	9.38	9	76.50	±	9.06	1.329	0.205
RT Lower lobe	9	79.88	±	8.81	9	86.38	±	9.33	1.433	0.174
RT Deep lobe	9	77.75	±	9.16	9	83.50	±	9.27	1.248	0.233
LT Upper lobe	9	68.50	±	7.35	9	75.63	±	11.06	1.518	0.151
LT Lower lobe	9	75.88	±	4.36	9	86.00	±	8.55	2.984	0.010*
LT Deep lobe	9	77.00	±	8.11	9	85.88	±	10.91	1.847	0.086

*Statistical significant.

_

Table 5. Post-stimulation ADC values for SMGs for pre-RTH & pre-chemotherapy in sequential group (9 patients who received sequential treatment).

Sub mandibular gland	ADC Pre chemotherapy Post stimulation			AI Pre I Post stir	RTH	T-test				
	Ν	Mean	±	SD	Ν	Mean	±	SD	t	p-value
RT Anterior lobe	9	87.38	±	10.85	9	93.88	±	12.57	1.107	0.287
RT Posterior lobe	9	87.00	±	9.50	9	97.13	±	13.35	1.748	0.102
LT Anterior lobe	9	86.63	±	11.61	9	96.63	±	14.03	1.553	0.143
LT Posterior lobe	9	89.25	±	11.32	9	98.88	±	14.47	1.482	0.161

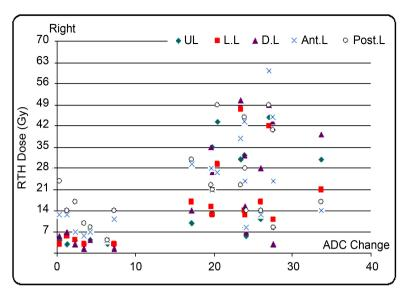

Figure 1. Change in DW-MRI ADC values of RT PGs & SMGs 3 months after therapy versus radiotherapy dose.

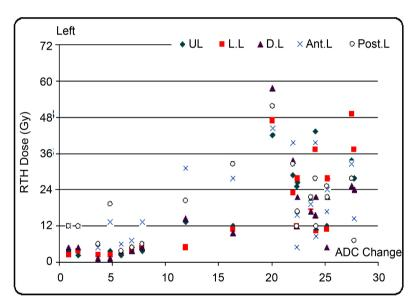

Figure 2. Change in DW-MRI ADC values of LT PGs & SMGs 3 months after therapy versus radiotherapy dose.

 Table 6. Radiotherapy doses delivered to salivary glands.

Radiotherapy dose						
RT Parotid Mean + SD	34.67 + 25.82					
LT Parotid	51.07 ± 20.02					
Mean ± SD	33.90 ± 27.97					
RT Submandibular Mean ± SD	40.92 + 27.92					
LT Submandibular						
Mean ± SD	39.86 ± 28.22					

In case of early glottic SCC, RTH dose delivered to RT Parotid & SMG was low and this correlated with low ADC changes while in cases of locally advanced stage, radiotherapy dose delivered to RT parotid & SMG was high and this correlated with marked changes in ADC values as shown in **Table 2**, and it was the same as regard LT parotid and LT SMG as shown in **Table 3**.

ADC change was statistically significant with site, stage and treatment modality, so high grade xerostomia was noticed in patients with locally advanced HNSCC treated with sequential therapy as shown in **Table 7**, **Table 8**, Case 1 & Case 2.

	Parotid	Sub mandibular	2	,
	ADC change	ADC change	χ^2	p-value
	$(Mean \pm SD)$	(Mean ± SD)		
Site				
Larynx	14.64 ± 12.73	15.55 ± 12.34	15 (2)	0.010*
Oropharynx	14.53 ± 10.21	18.06 ± 11.45	15.62	0.018*
Hypopharynx	15.77 ± 4.63	17.25 ± 5.69		
Sub site				
Glottic	14.32 ± 11.98	15.7 ± 13.24		
Supraglottic	15.11 ± 12.36	14.44 ± 12.04	12.86	0.021*
Tongue	14.56 ± 10.10	18.06 ± 14.12		
Post cricoids	15.77 ± 2.64	17.25 ± 5.66		
Performance				
0/1	12.23 ± 10.62	13.02 ± 11.42	6.88	0.441
2	14.87 ± 11.58	15.62 ± 12.57		
Stage				
II	11.58 ± 9.33	13.25 ± 10.96	11.21	0.054
III	14.04 ± 10.29	15.02 ± 13.32	11.21	0.054
IV	9.18 ± 7.86	10.35 ± 8.76		
T stage				
T2	10.23 ± 8.69	12.85 ± 9.89	10.00	0.042*
Т3	13.52 ± 11.46	15.21 ± 12.85	10.00	0.042*
T4	12.36 ± 10.68	12.79 ± 10.56		
N stage				
N0	12.48 ± 10.36	14.36 ± 11.55		
N1	14.75 ± 12.31	15.91 ± 12.89	6.88	0.031*
N2	15.29 ± 12.64	15.88 ± 9.88		
N3	11.57 ± 9.82	12.24 ± 10.23		

Table 7. Correlation between ADC changes and clinical characteristics.

*Statistical significant.

Table 8. Correlation between ADC changes and treatment modality.

	Sequential $(n = 8)$	CCRTH (n = 17)	Definitive (n = 18)	χ2	p-value
RT Parotid	17.2 ± 15.6	15.25 ± 14.31	14.6 ± 10.97		
LT Parotid	16.6 ± 12.4	15.23 ± 12.52	13.26 ± 11.61	10.22	0.007
RT Submandibular	17.23 ± 14.52	16.38 ± 13.67	15.18 ± 12.23	19.22	0.006*
LT Submandibular	17.19 ± 13.82	16.24 ± 13.14	14.14 ± 11.12		

*Statistical significant.

After completion of radiotherapy, patients were assessed for xerostomia using Michigan University xerostomia questionnaire. Mean XQ values were 53.7 with SD + 19.59 (65% of patients exceed severity criterion XQ > 30). Patients experienced xerostomia were 13 patients (65%) while 7 patients (35%) were not experiencing xerostomia.

Xerostomia related quality of life scale questionnaire (15 questions), the answer of each question were as follows: 1, 2, 3, 4, 5: defined as not at all, a little, moderately, quite a lot; and very much respectively. It was ranged between 15 -75. The higher the score was, the worse the quality of life.

Patients who had xerostomia with low quality of life, and high quality were reported in 10 patients (76.9%), 3 patients (23%). respectively however, low quality of life was reported in one patient (14.3%) and high quality in 6 patients (85.7%) in patients with no xerostomia. among HNSCC receiving RTH statistical significant association between quality of life and xerostomia ($p = 0.028^*$) as shown in **Table 9**.

Case 1 (**Figure 3**): Male patient aged 65 years old presented with supraglottic with pyriform sinus extension SCC T2N2 M0 was treated with sequential therapy.

Case 2 (**Figure 4**): Male patient aged 53 years old presented with glottic SCC T2N0 M0 was treated with definitive radiotherapy.

Table 9. Xerostomia and quality of life.

Vanastamia	Quality			
Xerostomia –	High	Low	— n	р
Xerostomia (+)	3 (25%)	21 (75%)	28	
Xerostomia (-)	12 (80%)	3 (20%)	15	0.028*
Total	15	24	43	

*Statistical significant.

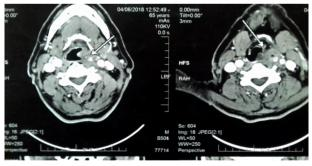

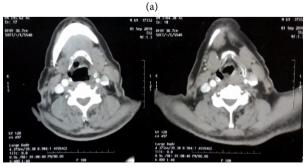

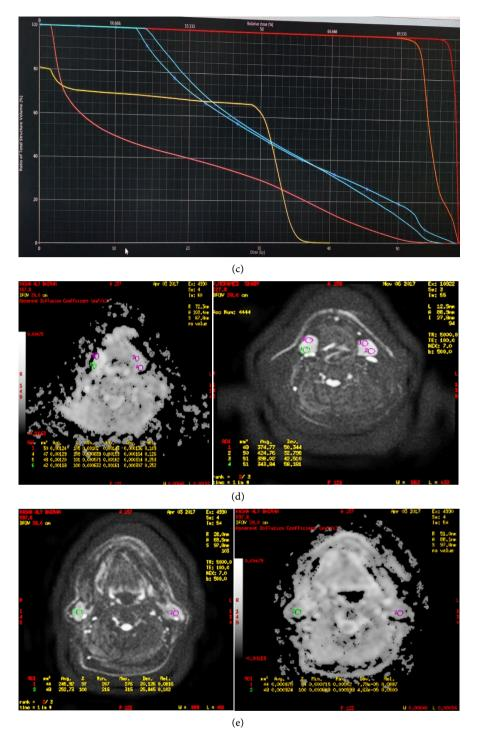

Figure 3. (a) Initial presentation of CT neck, shows supraglottic and glottic mass with bilateral cervical lymph node; (b) CT neck, one month after chemoradiotherapy end, shows complete response; (c) DVH of salivary glands shows: mean doses of RT & LT PGs (17.12 Gy & 17.59 Gy respectively) while mean dose of RT & LT SMGs are (62 Gy & 62.7 Gy respectively; (d) MRI diffusion of both SMGs post RTH, showing increased ADC value (post ROI of RT SMG, ADC value: 180×10^{-5} mm²/s) compared with pre-RT ADC value (116×10^{-5} mm²/s); (e) MRI diffusion of upper lobes of both PGs post RTH, showing increased ADC value (post ROI of RT PG, ADC value: 166×10^{-5} mm²/s) compared with pre-RT ADC value (80×10^{-5} mm²/s).

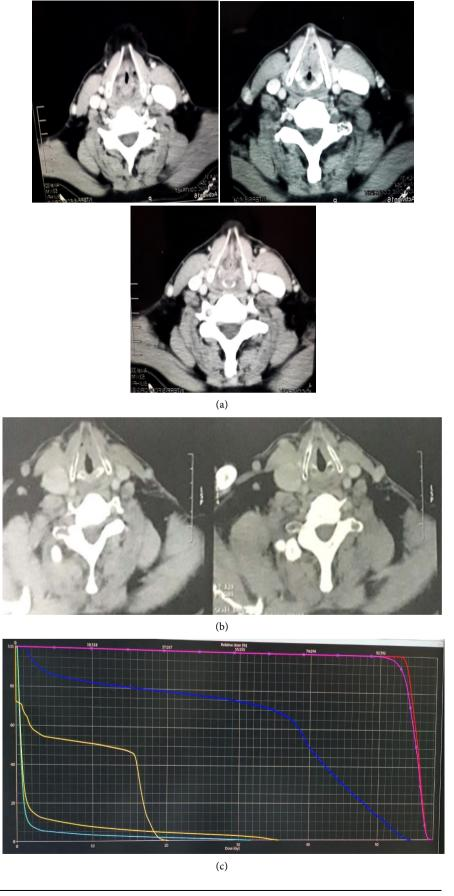

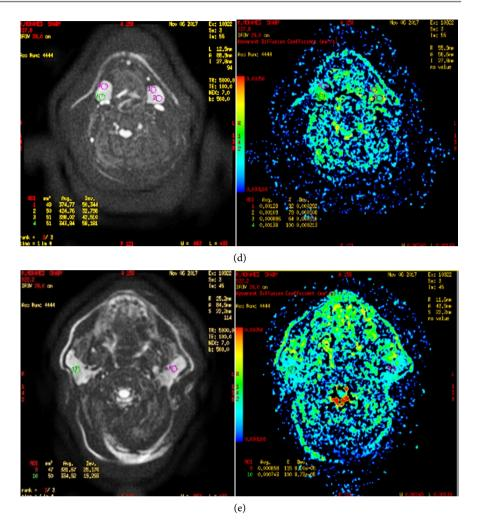

Figure 4. (a) Initial presentation CT neck, shows localized LT vocal cord mass without supraglottic extension; (b) CT neck, one month after definitive radiotherapy end, shows complete response; (c) DVH of salivary glands mean doses of RT & Lt PGs (0.28 Gy & 0.29 Gy respectively) while mean doses RT & LT SMG EARE (1.4 Gy & 1.5 Gy respectively); (d) MRI diffusion of both SMGs post RTH, showing increased ADC value (post ROI of RT SMG, ADC value: 115×10^{-5} mm²/s) compared with pre-RT ADC value (102 × 10^{-5} mm²/s); (e) MRI diffusion of upper lobes of both PGs post RTH, showing increased ADC value (post ROI of RT PG, ADC value: 67×10^{-5} mm²/s) compared with pre-RT ADC value (62 × 10^{-5} mm²/s).

6. Discussion

In all head and neck cancers, multidisciplinary strategy should be used, the treatment choice for head and neck cancers is based on the site or extension of the primary tumor [2].

In different combinations, surgery, radiation, and chemotherapy are used to manage HNC. Early-stage disease (stage I and stage II) is generally handled with surgery or radiation alone. Treatment involves platinum-based chemo radiation, with or without induction chemotherapy (IC) as a sequential therapy for most patients with locally advanced disease (stage III and IVA/B [2]).

For locally advanced head neck SCC chemoradiotherapy produces compara-

ble results to surgery and radiotherapy but at the expense of side effects. However, parotid (PG) and Submandibular gland toxicity leads to loss of gland function [14].

Xerostomia is the most prominent complication in patients with head and neck carcinoma after radiotherapy (RTH) because radiation fields often involve bilaterally salivary glands, which are particularly radiosensitive [15].

Radiation-induced xerostomia is usually followed by impaired saliva processing and consequent co-morbidities such as oral infections, dental caries, loss of taste and dysphagia, which considerably decrease the quality of life of long-term RTH survivor [15].

It is proposed that diffusion-weighted magnetic resonance imaging (DW-MRI) is a promising procedure for evaluating changes due to radiotherapy. Our objective was to define the impact of RT/CRT on salivary gland before and after treatment s using DW-MRI [15].

The present study enrolled 43 patients with head and neck squamous cell carcinoma treated with definitive radiotherapy, sequential therapy or concurrent chemoradiotherapy at Clinical Oncology and Nuclear Medicine & MRI diffusion scans were done at Diagnostic Radiology Departments Tanta University Hospitals throughout the period from May 2016 to May 2019.

AS regard xerostomia we characterized the distribution of ADC values in the parotid and submandibular glands at rest and in a stimulated state before and after RT. In the current study results showed that gustatory stimulation and radiation both changed the ADC values of the parotid and submandibular glands. In the present study, The SMGs received a mean dose of 39.86 + 28.22 Gy & the mean dose to the entire RT & LT parotid glands was 34.67 Gy and 33.90 Gy respectively. Our results were in harmony with that of Doornaert *et al.*, 2015 who reported that the mean dose to the entire RT & LT parotid glands was 43.9 Gy and 31.4 Gy respectively and the SMGs received a mean dose of 59.4 - 73.2 Gy [16].

The histological composition of submandibular glands is different from parotid glands. At resting state, they contribute to about 70% of all saliva. The severity of xerostomia is influenced markedly by hypo function of submandibular gland. Therefore, role of IMRT in sparing them should be evaluated [4].

• Parotid glands (PG):

According to site, when comparing the PG ROIs, in all time periods, including prior to treatment, there was a difference in ADC results, with the lower and deep ROIs having higher ADC values than the upper ROIs and this is consistent with Doornaert *et al.*, 2015 [16]. We found that in pre-stimulation, Post-RTH ADC values were significantly higher than Pre-RTH values (p < 0.001) and this is consistent with Doornaert *et al.*, 2015 [16].

Post-stimulation, we found that Post-RTH ADC values of PGs were higher than at rest and this was significant only for LT upper lobe of PG (p: 0.009*) and this is consistent with Zhang *et al.*, 2013 [14]. In the current study at rest, we

found that ADC values were higher in pre-RTH than pre-chemotherapy. However it isn't statistically significant except for LT lower lobe. ADC change of PGs was higher in patients with T3 N2 hypopharyngeal carcinoma who received sequential therapy and it was statistically significant.

• Submandibular glands:

Post-RTH ADC values of SMGs at rest were significantly higher than pre-RTH values (p < 0.001 and this is consistent with Doornaert *et al.*, 2015. Post-stimulation, we found that post-RTH ADC values of SMGs were significantly higher than at rest (p: 0.004) this is consistent with Doornaert *et al.*, 2015. In the present study at rest, we found that pre-RTH ADC values of SMGs were higher than pre-chemotherapy values. However it isn't significant. ADC changes of SMGs were higher in patients with T3 N1, 2 oropharyngeal carcinoma who received sequential therapy and it was statistically significant. In all time settings, parotid gland ADC values were less than the SMG and this was consistent with Doornaert *et al.*, 2015 [16].

According to Zhang *et al.*, 2018 for parotid gland, it was shown that the loss of gland function was found to increase and the minimal gland hypofunnction was reported at <10 - 15 Gy mean dose. At radiation dose of 20 - 40 Gy there was gradual increase in loss of gland function. At doses greater than 75 Gy, the loss of gland function reached up to 75% [4].

However overall response in sequential & CCRTH groups was higher than the group of definitive RTH, xerostomia was developed in sequential & CCRTH groups more than that of definitive RTH.

According to Zhang *et al.*, 2018 xerostomia improved over time after IMRT, the potential benefits gained from IMRT were not apparent until 6 months or more after therapy [4]. As regard xerostomia questionnaire, 65% of patients experienced moderated to sever degrees of xerostomia similar to Darwis *et al.*, 2017 who reported that 65% of patients had xerostomia According to xerostomia related quality of life scale questionnaire, 76.9% of patients who had xerostomia had low quality of life in compared to Darwis *et al.*, 2017 who reported that 57.7% of patients who had xerostomia had low quality of life in compared to Darwis *et al.*, 2017 who reported that 57.7% of patients who had xerostomia had low quality of life 11].

Cross-tabulation between xerostomia on the quality of life among head and neck cancer patients undergoing radiotherapy showed p = 0.028 means that there was a significant relationship between xerostomia and quality of life.

7. Conclusions

Diffusion weighted MRI is a non-invasive procedure for evaluating the function of the salivary gland in patients with radiation-induced xerostomia. As regard treatment modalities. ADC changes in both PGs & SMGs were significantly higher in patients who received sequential therapy. ADC values for the PG were lower than the SMG at all time ADC change of PGs was higher in hypopharyngeal carcinoma, while ADC change of SMGs higher in oropharyngeal carcinoma.ADC change in PGs & SMGs was higher in T3, N1 & N2.

Xerostomia was significantly related to the quality of life. Xerostomia questionnaire is a useful tool for assessment of quality of life for patients with radiation induced xerostomia.

Recommendation

- Submandibular gland sparing can reduce the risk of xerostomia.
- New modalities of radiotherapy are suggested, such as IMRT, IT has an important and efficient role in decreasing doses to salivary glands and consequently xerostomia decreases.
- A comparative study is recommended between sequential or CCRTH with IMRT versus 3D conformal definitive RTH with evaluation of xerostomia.
- Large sample size is recommended for better evaluation of xerostomia.

Conflicts of Interest

The authors declare no conflicts of interest regarding the publication of this paper.

References

- Siegel, R., Miller, K. and Jemal, A. (2017) Cancer Statistics, 2017. CA: A Cancer Journal for Clinicians, 67, 7-30. <u>https://doi.org/10.3322/caac.21387</u>
- [2] Al-Saleh, K., Eid, R., Haddad, F.G.H., Saleh, N.K. and Kourie, R. (2018) New Developments in the Management of Head and Neck Cancer-Impact of Pembrolizumab. *Therapeutics and Clinical Risk Management*, 14, 295-303. https://doi.org/10.2147/TCRM.S125059
- [3] Shavi, G.R., Thakur, B., Bhambal, A., Jain, S., Singh, V. and Shukla, A. (2015) Oral Health Related Quality of Life in Patients of Head and Neck Cancer Attending Cancer Hospital of Bhopal City, India. *Journal of International Oral Health*, 7, 21-27.
- [4] Zhang, Y., Ou, D., Gu, Y., He, X. and Peng, W. (2018) Evaluation of Salivary Gland Function Using Diffusion-Weighted Magnetic Resonance Imaging for Follow-up of Radiation-Induced Xerostomia. *Korean Journal of Radiology*, **19**, 758-766. <u>https://doi.org/10.3348/kjr.2018.19.4.758</u>
- [5] Jingjiao, L., Huang, P., Changsheng, M., Yue, Z., Jinhu, C., Yueqiang, L., et al. (2018) Parotid Gland Radiation Dose Xerostomia Relationships Based on Actual Delivered Dose for Nasopharyngeal Carcinoma. *The Journal of Applied Clinical Medical Physics*, 19, 251-260. <u>https://doi.org/10.1002/acm2.12327</u>
- [6] Zhang, Q., Wei, Y.M., Qi, Y.G. and Li, B.S. (2018) Early Changes in Apparent Diffusion Coefficient for Salivary Glands during Radiotherapy for Nasopharyngeal Carcinoma Associated with Xerostomia. *Korean Journal of Radiology*, 19, 328-333. <u>https://doi.org/10.3348/kjr.2018.19.2.328</u>
- [7] Loimu, V., Seppälä, T., Kapanen, M., Tuomikoski, L., Nurmi, H., Mäkitie, Tenhunen, M., *et al.* (2017) Diffusion-Weighted Magnetic Resonance Imaging for Evaluation of Salivary Gland Function in Head and Neck Cancer Patients Treated with Intensity-Modulated Radiotherapy. *Radiotherapy and Oncology*, **122**, 178-184.

https://doi.org/10.1016/j.radonc.2016.07.008

- [8] Xu, X.Q., Choi, Y.J., Sung, Y.S., Yoon, R.G., Jang, S.W., Park, J.E., et al. (2016) Intravoxel Incoherent Motion MR Imaging in the Head and Neck: Correlation with Dynamic Contrast-Enhanced MR Imaging and Diffusion-Weighted Imaging. Korean Journal of Radiology, 17, 641-649. https://doi.org/10.3348/kjr.2016.17.5.641
- [9] Amid, M.B. (2017) Part II Head and Neck in: AJCC Cancer Staging Manual. 8th Edition, Springer, New York.
- [10] Atikson, T.M., Ryan, S., Bennett, A.V., Stover, A.M., Saracino, R.M., Rogak, L.J., et al. (2016) The Association between Cinicia Based Common Terminology Criteria Adverse Events (CTACE) and Patient Reported Outcomes (PRO_0: A Systematic Review). Support Care Cancer, 24, 3669. https://doi.org/10.1007/s00520-016-3297-9
- [11] Cox, J.D., Stetz, J. and Pajak, T.F. (1995) Toxicity Criteria of the Radiation Therapy Oncology (RTOG) and the European Organii: 2525-34zation for Research and Treatment of Cancer (EORTC). *International Journal of Radiation Oncology, Biology, Physics*, **31**, 1341-1346. <u>https://doi.org/10.1016/0360-3016(95)00060-C</u>
- [12] Drix, P., Nutys, S. and Van Den Bogaert, W. (2006) Radiation Induced Xerostomia in Patients with Head and Neck Cancer: A Literature Review. *Cancer*, 7, 2525-2534. https://doi.org/10.1002/cncr.22302
- [13] IBM SPSS Data Collection Diveristiure.
- [14] Jaume, M., Lluís Brunet, L., Eduard Lahor, S., *et al.* (2015) Salivary Secretory Disorders, Inducing Drugs, and Clinical Management. *International Journal of Medical Sciences*, **12**, 811-824. <u>https://doi.org/10.7150/ijms.12912</u>
- [15] Zhang, Y., Ou, D., Gu, Y., He, X., Peng, W., Mao, J., et al. (2013) Diffusion-Weighted MR Imaging of Salivary Glands with Gustatory Stimulation: Comparison before and after Radiotherapy. Acta Radiologica, 54, 928-933. https://doi.org/10.1177/0284185113491089
- [16] Doornaert, P., Dahele, M., Ljumanovic, R., Bree, R., Slotman, B.J. and Castelijns, J.A. (2015) Use of Diffusion-Weighted Magnetic Resonance Imaging (DW-MRI) to Investigate the Effect of Chemoradiotherapy on the Salivary Glands. *Acta Oncologica*, 54, 1068-1071. <u>https://doi.org/10.3109/0284186X.2014.987357</u>
- [17] Darwis, A.F., Hasibuan, S. and Tarigan, H.N. (2017) Effect Ofxerostomia on Quality of Life in Head and Neck Cancer Patients Undergoing Radiotherapy at RSUP H. Adam Malik Medan. Advances in Health Sciences Research, 8, 11-15.

Abbreviations

ADC: Apparent diffusion coefficient; CCRTH: concurrent chemoradiotherapy; DW-MRI: diffusion, weighted magnetic resonance image; HNSCC: head and neck squamous cell carcinoma; NCI-CTC: national cancer institute-common toxicity criteria; PG: parotid gland; ROI: region of interest; RTH: radiotherapy; SGS: salivary gland scintigraphy; SMG: submandibular salivary gland.