

ISSN Online: 2160-8717 ISSN Print: 2160-8709

Craniofacial Horn Injuries: Rares Lesional Entities at the University Hospital of Bouaké (Côte d'Ivoire)

Eric Kouassi Zegbeh-N'Guessan¹*, Adoubs Célestin Benie², Gohi Serge Irie Bi³, Rokiatou Kone-Kamate¹, Serge Yao Konan⁴, Grébéret Emmanuel Crezoit¹

¹Department of Odontostomatology and Maxillofacial Surgery of the University Hospital of Bouaké, Côte d'Ivoire

Email: *zndes@yahoo.fr

How to cite this paper: Zegbeh-N'Guessan, E.K., Benie, A.C., Bi, G.S.I., Kone-Kamate, R., Konan, S.Y. and Crezoit, G.E. (2018) Craniofacial Horn Injuries: Rares Lesional Entities at the University Hospital of Bouaké (Côte d'Ivoire). *Open Journal of Stomatology*, **8**, 250-257.

https://doi.org/10.4236/ojst.2018.87023

Received: May 14, 2018 Accepted: July 9, 2018 Published: July 12, 2018

Copyright © 2018 by authors and Scientific Research Publishing Inc. This work is licensed under the Creative Commons Attribution International License (CC BY 4.0).

http://creativecommons.org/licenses/by/4.0/





Abstract

Aim: Describe the epidemiological, clinical and therapeutic particularities of craniofacial trauma by encornment. Type of study: This was a retrospective and descriptive study. Material and methods: It took place in the surgical emergency departments of Bouaké (Côte d'Ivoire) University Hospital from January 2013 to December 2017, for a period of 5 years. It focused on patients of 0 to 5 years old admitted for craniofacial trauma involving the horn of a bovine. Results: Of the 26 cases of traumatic encornment, 11 were craniofacial location (42%). There were 9 male and 2 female victims. The average age was 10.54 years with extremes of 6 months and 24 years. Patients came from rural areas of Côte d'Ivoire. Bovids were responsible for all causal encornements. The lesions involved the scalp (3 cases) and the face (8 cases). The lesions were cutaneous-musculo skeletal in 7 cases. The surgical treatment included debridement associated to a suture in all cases and associated with maxillo mandibular blockage in 3 cases and duro-cranioplasty in one case. Conclusion: In the local context, facial cranio traumatism by encornement is rare and seems to be essentially infantile, masculine and rural problem.

Keywords

Cranio, Facial, Trauma, Encornement, Cow

1. Introduction

Cattle can cause serious and sometimes fatal injuries [1]. In case of human ag-

²Department of Pediatric Surgery CHU, Bouaké, Côte d'Ivoire

³Resuscitation and Anesthesiology Department of the University Hospital of Bouaké, Côte d'Ivoire

⁴Department of Neurosurgery of the University Hospital of Bouaké, Côte d'Ivoire

gression, cattle most often use their horns [2] and can reach all parts of the human body with some local sepsis to be considered in management [3]. Bovine horn injuries to the head and neck are less common than genital and abdominal injuries, but are more serious and more likely to cause death [3] [4]. The injuries caused by the horn may be due to cattle but also to other animals. This type of injury is common in Spain and the Ibero-American countries, where bull-fighting, heifers and bullfights are common place. Apart from attractions, these are professionals who are exposed to these traumas: veterinarians, breeders and cattle slaughterers etc. [3]. In India, the frequency of cattle accidents is directly related to the phenomenon of bulls and cows roaming the parks, feeding on grass and basking in the sun in metropolitan cities [2]. In Africa, the existence of trauma caused by cattle on farms is known, the frequency and severity of lesions are the least known [5] [6]. In Ivory Coast, Bouaké is the capital of the center and the north of the country which has been separated from the rest of the country because of the military-civil conflict for nearly 10 years [7]. This has resulted in a change in the socio-demographic configuration and a reduction of the hospital technical platform. This suggests the difficulty that could be represented by the preventive and curative management of craniofacial lesions by encornment in such a context. To compensate for the insufficiency of local epidemiological data and to optimize the management of cranio-facial lesions by horn, it seems appropriate to establish a local database using a study whose aim was to determine the epidemiological, clinical and therapeutic characteristics of craniofacial trauma by animal horns.

2. Material and Methods

This was a retrospective and descriptive study that took place in the surgical emergencies of the CHU Bouaké from January 2013 to December 2017, a period of 5 years. It concerned all patients admitted for craniofacial trauma by horn. All cranio-facial lesions resulting from an animal aggression with a causative agent other than horns were not included in the study. The studied parameters were epidemiological (frequency, age, sex, location, activity), clinical (circumstance and description of lesions) and therapeutic (medical and surgical). Cranio-facial computed tomography (CT) and/or standard radiography were systematically requested and performed. The data were collected from a survey form developed for this purpose and then processed using Epidata and SPSS software in its French version. The entries, tables and graphs were made with the software Word 2007 and Excel 2007.

The different study protocols carried out have been validated by a local ethics committee.

3. Results

Of the 26 patients admitted for the period, 11 were traumatized craniofacial (42%). There were 9 boys and 2 girls. Ten of the patients (90.9%) had an age

whose extremes were 6 months and 14 years. One patient was 24 years old and the mean age of the entire study population was 10.54 years. The animals causing the trauma were all oxen. Patients came from a rural area in the central region of Côte d'Ivoire in 4 cases and in the northern region in 7 cases. Horning occurred in the context of domestic accidents (4 cases), field work (4 cases) and pastoral activities (3 cases). During trauma, the patients were standing (7 cases) or in supine position (4 cases). Examination of consciousness was normal in 9 patients and impaired in 2 patients. The locations of the cranio-facial lesions are presented in Table 1. The wounds had a linear form in 3 cases, punctiform in 2 cases and arciform in 6 cases. The banks were regular in 8 cases, irregular in 1 case and contused in 2 cases. Outside the skin, muscle, mucous and bone planes could also be damaged (Table 2 and Figure 1). Brain tissue was reached in 2 cases. The bone lesions were mandibular (2 cases), occipital (2 cases), frontal (1 case), maxillary (1 case) and naso-maxillary (1 case) (Figure 2(a) and Figure 3). Computed tomography was performed in 3 patients and standard radiographs in 8 cases. Management was performed in odontostomatology and maxillofacial surgery (7 cases), pediatric surgery (2 cases) and neurosurgery (2 cases). Two of the patients stayed in intensive care. In all cases, antitetanus serum and probabilistic bi antibiotic therapy based on 3rd generation cephalosporin and imidazole was administered. Vaccines against meningitis were performed in 2 cases. Surgical treatment was necessary in all cases (Table 3) (Figure 2(b)). The average duration of admission was 4 days. The evolution was favorable in 9 cases. Postoperative complications were marked by suppuration in one case. One of the patients was lost to follow-up after the surgical treatment.

Table 1. Distribution by location of facial wounds.

Location of wounds		Effective	Percentage (%)
Scalp (occipital region)		3	27.27
	Cheekregion	3	27.27
	Mental	2	18.19
Face	Nasojugal region	1	9.09
	Labio-jugal region	1	9.09
	Frontal	1	9.09
	Total	11	100

Table 2. Distribution according to the lesional plans.

Injury plans	Effective	Percentage %
Skin and muscle and bone	7	63.64
Skin and muscle and mucosa (transfixiant)	2	18.18
Skin and muscle	2	18.18
Total	11	100%

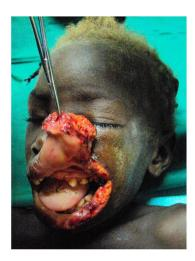

Figure 1. Transfixingarciformwound of the leftcheek.

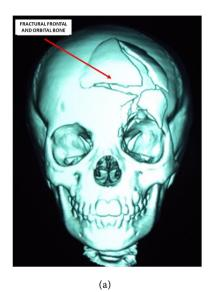

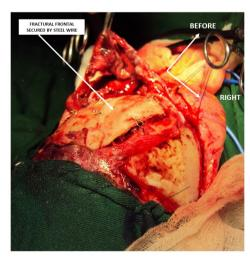

(b) Figure 2. (a) Frontal craniocephalic wound; (b) Frontal cranioplasty.

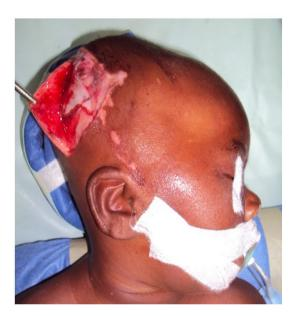

Figure 3. Occipital craniocephaliquewound.

Table 3. Distribution according to surgical treatment.

Surgicaltreatment	Effective	Percentage %
Suture	7	63.64
Suture with maxillo-mandibular locking	3	27.27
Suture withduroplasty and cranioplasty	1	9.09
Total	11	100%

4. Discussion

Among cranio-facial injuries, cranio-facial lesions were relatively common. But overall, the frequency of said lesions was low. The number of cases could potentially be higher if one could count the victims in care outside the medical community or deceased before their admission to a reference health center. Nevertheless, despite this bias as described, the frequency of cranio-facial lesions by horn is less important in some countries culturally attached to attractions related to horned animals. Martinez-Ramos found 3.1% facial lesions and 16% Chambers [8] [9]. The largest series of recorded cases of coronary injury showed an average age of between 20 and 30 years [3]. In our context, the patients were children in 90% of the cases, with an average age of 10 years. They all came from rural areas and the majority practiced agropastoral activities. It is clear that the poverty inherent in the countries of sub-Saharan Africa leads to the deterioration of the living conditions of households who are forced to favor their daily survival rather than to prepare their future well-being. In other words, they immediately use the productive capacity of children in the labor market [10] [11]. The central and northern regions of Côte d'Ivoire also seem to be affected by these phenomena, and oxen are ideal animals for pulling agricultural carts [12]. In Burkina Faso, 80% of the inhabitants live from agriculture and livestock farming. Livestock is the essential cultural and professional activity of Fulani who make up 10% of the population of Burkina Faso [13]. Other children are apprentice cowherd at a very young age, as is the case in other parts of Africa such as Chad [14]. This proximity to these animals with unpredictable mood constantly exposes them to this type of incident. This also raises a problem of parental responsibility. Among the craniofacial lesions, the face was most often affected and the victims were most often standing. Indeed the small size of the children was at the origin of a quasi equivalence of height between their head and that of the cattle. Adults tend to have the abdomen and genitals at the level of bovine horns [2]. The wounds in the study were most often arciform and deep with bone penetration sometimes in the brain [15] [16]. However, if we consider the work of Rani et al., lesions of the bull's horn are bruises, lacerations, penetrating wounds but rarely fractures [2]. It is possible to find the reason for the frequency of fractures in our study in the texture of the bones of children and adolescents in the mineralization phase. To this must be added malnutrition, common among children in rural areas and likely to slow bone mineralization [17]. Other authors justify bone fractures by the proximity of skull bones and the protected side by more or less fine layers of soft tissue [13]. The practice of dehorning which is widespread in Western countries such as France and which would be beneficial for the protection of children living near livestock in Côte d'Ivoire [18] should be considered. Bi antibiotic therapy and tetanus prevention have been systematically performed. Prevention against meningitis has been carried out in cases of suspicion of osteo-dural breach. All these precautions were in response to the high potential of septic sores caused by horns. In addition, Chambers et al described bovine horn lesions as single lesions associated with lacerations, bruises and infections [9]. This presumed sepsis of the lesions also explains the latency of the surgical management which allows debridement of the wound and avoids an outbreak of germs in a vacuum. This is probably the reason why Lloyd et al have historically indicated that suture wounds were left open or partially open, with broad-spectrum antibiotic therapy [19]. The evolution has been favorable most often. This is because vital and noble organs were rarely affected. Suppuration observed postoperatively was due to either a lack of antibiotic coverage or a debridement defect of the initial wound. It must be assumed that the rising curve of the trajectory of the bull's horns limits the deep penetration of vital craniofacial organs such as the brain [3].

5. Conclusion

At the end of this study, it should be noted that the low sampling rate does not allow us to be formal about socio-demographic and clinical trends. Nevertheless, in our context, it is possible to point out certain evidences as to the essentially infantile, masculine and rural character of craniofacial traumatisms by horns.

Conflict of Interest

The authors declare no conflict of interest.

References

- [1] Dogan, K.H., Demirci, S., Erkol, Z., Sunam, G.S. and Kucukkartallar, T.J. (2008) Injuries and Deaths Occurring as a Result of Bull Attack. *Journal of Agromedicine*, 13, 191-196. https://doi.org/10.1080/10599240802405975
- [2] Rani, M., Rohit, S.A. and Dikshit, P.C. (2010) Injuries by Bull Horns: Patterns and Prevention Protocols. *Anil Aggrawal's Internet Journal of Forensic Medicine and Toxicology*, 11, 26 p. http://www.anilaggrawal.com/ij/vol011no001/papers/paper004.html
- [3] Crespo Escudero, J.L., Arenaz Búa, J., Luaces Rey, R., García-Rozado, Á., Rey Biel, J., López-Cedrún, J.L., *et al.* (2006) Heridaporasta de toro en el áreamaxilofacial: Revisión de la literatura y presentación de un caso. *Rev Esp Cir Oral y Maxilofac*, **80**, 16-22.
- [4] Spiotta, A.M. and Matoses, S.M. (2011) Neurosurgical Consideration after Bull Goring during Festivities in Spain and Latin América. *Neurosurgery*, 69, 455-461. https://doi.org/10.1227/NEU.0b013e3182191fb1
- [5] Gilyoma, J.M., Mabula, J.B. and Chalya, P.L. (2013) Animal-Related Injuries in a Resource-Limited Setting: Experiencesfrom a Tertiary Health Institution in Northwestern Tanzania. World Journal of Emergency Surgery, 8, 7. https://doi.org/10.1186/1749-7922-8-7
- [6] Eid, H.O., Ashraf, A.F. and Abu-Zidan, F.M. (2015) Epidemiology of Animal-Related Injuries in a High-Income Developing Country. *Ulus Travma Acil Cerrahi Derg*, 21, 134-138.
- [7] Krah, K.L., Yao, I.B., Séry, B.J.L.N., M'bra, K.I., Bénié, A.C., Kouassi, K.J.E., et al. (2013) Données épidémiologiques des accidents de moto aux urgences chirurgicales du CHU de Bouaké. Revue Internationale Des Sciences Medicales, 15, 161-164.
- [8] Martinez-Ramos, D., Miralles-tena, J.M., Escrig-sos, J., Traver-Martinez, G., Cisneros-Reig, I. and Salvador-Sanchis, J.L. (2006) Heridasporasta de toro en el hospitalgeneral de Castellon: Estudio de 387 pacientes. *Cirugía Española*, 80, 16-22. https://doi.org/10.1016/S0009-739X(06)70910-1
- [9] Chambers, O., Giraud, C., Gouffrant, J.M. and Deboy, C. (2003) A Detailed Examination of Injuries to the Head and Neck Caused by Bull Fighting and of Their Surgical Treatment: The Role of Cervicofacial Surgeon. *Revue de laryngologie-otologie-rhinologie*, 124, 221-228.
- [10] Grootaert, C. and Kanbur, R. (1995) Child Labor: A Review. The World Bank (Policy ResearchWorking Paper), Washington DC, 1454.
- [11] Basu, K. and Van, P. (1998) The Economics of Childlabor. *The American Economic Review*, **88**, 450-477.
- [12] Ouedraogo, S., Zaré, C., Zida, M., Savadogo, J., Windsouri, M., Ouangre, E., Bandre, E. and Traore, S. (2017) Child Abdominal Trauma Due to Attack of Cattles While Working on Farms in Burkina Faso. *Surgical Science*, 8, 481-487. https://doi.org/10.4236/ss.2017.811053
- [13] Napon, C., Dravé, A. and Kaboré, J. (2009) Épilepsie par encornement bovin (zébu): A propos d'un cas au Burkina Faso. *Bulletin De La Societe De Pathologie Exotique*, **102**, 217-218.
- [14] Arditi, C. (2005) "les enfants bouviers" du sud du tchad, nouveau esclaves ou apprentis éleveurs? In Cahier d'études africaines [en ligne], 179-180. https://journals.openedition.org/etudesafricaines/14976
- [15] Suryapratap, S. (2009) An Unusual Case of Compound Depressed Skull Fracture.

- Journal of Surgery Pakistan (Internation), 14, 184-186.
- [16] Inoha, S., Suzuki, S., Fukui, M., Nakao, K., Miyazono, M. and Kanikaseda, K. (1997) A Penetrating Cranio-Facial Injury Due to a Nail Gun Accident. *No Shinkei Geka*, 25, 635-639.
- [17] Picherot, G. and Stheneur, C. (2014) Addiction de l'enfant et de l'adolescent. et Pédiatrie, DOIN, Ed. Collection: Progrès en pédiatrie. John Libbey Eurotext, Paris, 111-118.
- [18] Kling-Eveillard, F., Dockes, A.-C., Ribaud, D. and Mirabito, L. (2009) L'écornage des bovins en France: Etat des lieux des pratiques et des représentations. *Renc. Rech. Ruminants*, **16**, 249-252.
- [19] Lloyd, M.S. (2004) Matados versus Taurus: Bull Gore Injury. Annals of the Royal College of Surgeons of England, 86, 3-4. https://doi.org/10.1308/003588404772614597