

ISSN Online: 2164-5337 ISSN Print: 2164-5329

Brugada Syndrome Type 1 Electrocardiogram Pattern Induced by Fever in a Black African: A Case Report

Soulemane Pessinaba¹*, Ekpé Togbossi¹, Wiyaou Kaziga¹, Baete Koudéma¹, Pizeriwé Dossim¹, Komlavi Yayehd¹, Mohamed Kpélafia¹, Nkenon Watani N'Da¹, Borgatia Atta², Tchaa Tchérou², Yaovi Afassinou³, Machihude Pio², Soodougoua Baragou³, Adama Kane⁴, Findibe Damorou¹

¹Cardiology Department, Campus Teaching Hospital, Lome, Togo

Email: *spessinaba@yahoo.fr

How to cite this paper: Pessinaba, S., Togbossi, E., Kaziga, W., Koudéma, B., Dossim, P., Yayehd, K., Kpélafia, M., N'Da, N.W., Atta, B., Tchérou, T., Afassinou, Y., Pio, M., Baragou, S., Kane, A. and Damorou, F. (2020) Brugada Syndrome Type 1 Electrocardiogram Pattern Induced by Fever in a Black African: A Case Report. World Journal of Cardiovascular Diseases,

https://doi.org/10.4236/wjcd.2020.108055

Received: July 12, 2020 Accepted: August 18, 2020 Published: August 21, 2020

Copyright © 2020 by author(s) and Scientific Research Publishing Inc. This work is licensed under the Creative Commons Attribution International License (CC BY 4.0).

http://creativecommons.org/licenses/by/4.0/





Abstract

Brugada syndrome is a channelopathy that can be familial or sporadic. It is a major cause of sudden death in young people with no obvious heart structural abnormality. The electrocardiogram can be dynamic over time with sometimes normalization. Several pathophysiological conditions are known to induce the electrocardiographic expression of the syndrome. We report here the case of a 65-year-old hypertensive man, without syncope or family sudden death history who was hospitalized for shigella gastroenteritis. Electrocardiogram during fever showed an incomplete block and ST segment elevation with negative T waves in V1 and V2 suggested type 1 Brugada syndrome. Troponin was negative. Electrocardiogram after fever recovered an incomplete right block and normalization of the ST segment. Electrocardiogram should be performed in patients admitted to the emergency unit for infectious syndrome in our countries. This may reveal a number of patients with Brugada syndrome abnormalities.

Keywords

Brugada Syndrome, Electrocardiogram, Fever

1. Introduction

Brugada syndrome is a channelopathy that can be familial or sporadic. It is a major cause of sudden death in young people with no obvious heart structural

²Cardiology Department, Kara Teaching Hospital, Kara, Togo

³Cardiology Department, Sylvanus Olympio Teaching Hospital, Lome, Togo

⁴Cardiology Department, Saint-Louis Hospital, Saint-Louis, Senegal

abnormality. The electrocardiogram (ECG) can be dynamic over time with sometimes normalization. Several pathophysiological conditions and drugs are known to induce the electrocardiographic expression of the syndrome [1] [2] [3]. We report a case of a black African patient whose electrocardiographic expression was exposed by fever.

2. Case Presentation

A 65-year-old hypertensive patient known for 10 years, was received in the emergency department of the Campus teaching hospital for, abdominal pain, mucous and bloody stools; and fever. There was no chest pain or syncope. The patient did not report any episodes of palpitations or syncope in the past. There was no history of family sudden death or known family heart disease. On admission the temperature was 40°C, blood pressure was 155/95 mmHg, heart rate was 95 bpm. Physical examination had found regular heart sounds and abdominal tenderness.

ECG twelve (12) leads had objectified a regular sinus rhythm at 90 bpm, incomplete right branch block with ST segment elevation and T waves negative in the right precordial leads (V1, V2), typically corresponding to type 1 Brugada syndrome (**Figure 1**). Echocardiography was normal. Troponins I and CK-MB were normal. Potassium was 4.5 mmol/L (3.5 - 5 mmol/L), Sodium 132 mmol/L (133 - 143 mmol/L) and chlorine 101 mmol/L (95 - 105 mmol/L). ECG 6 and 24 hours later were identical to the first. White blood cells were at 12,500/mm³ and stools examination had found "*Shigella* sp.".

Treatment made was paracetamol, ciprofloxacin and metronidazole. Evolution was favorable with apyrexia (36°4) after 48 hours of treatment. ECG performed during apyrexia had objectified incomplete right block and a normalization of the ST segment (**Figure 2**).

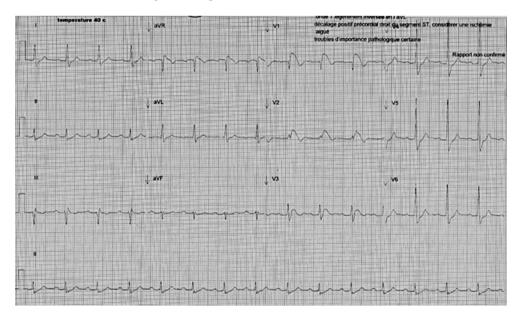

Figure 1. Brugada type 1 with fever at 40°5C.

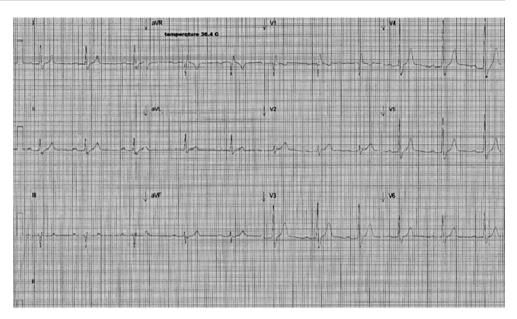

Figure 2. Incomplete right branch block with regression of the ST segment elevation at 36°4C.

3. Discussion

Brugada syndrome is a rare channelopathy. The worldwide prevalence is estimated at 0.5 per 1000 [4]. Brugada syndrome is widespread in Southeast Asia and type-2/3 Brugada pattern is more frequent [4]. To our knowledge, there are no data or cases reported in Sub-Saharan Africa. A few rare clinical cases have been described in black Africans [5] [6] [7].

Brugada syndrome is a purely electrical genetic disease with no identifiable heart structural abnormality. In this condition, genetic abnormalities lead to an inability of the sodium channel to express itself, but also to a reduction in sodium current or rapid inactivation of the channel [8]. The dysfunction of sodium channels causes heterogeneity of repolarization between the myocytes of the endocardial and epicardial layers which is reflected on ECG by ST segment elevation and which promotes the initiation of polymorphic ventricular tachycardia [9]. Accelerated sodium channel inactivation can be temperature sensitive [10]. Fever can also affect the conductance of sodium channel. Cases of Brugada Syndrome during fever and taking substances such as Marijuana had been reported [11] [12] [13]. To our knowledge, our case is the first reported in Sub-Saharan Africa. This observation challenges us on the rarity of the affection in Africa. Perhaps it contributes to the deaths of infectious diseases in our countries, as Aba had already pointed out [5].

The absence of symptoms and a family history of sudden death appears to be a good prognosis, but caution should be exercised [12]. In these patients, prompt treatment and consultation in an emergency unit are indicated in the event of fever.

ECG should be performed in patients admitted to the emergency unit for infectious syndrome in our countries. This may reveal a number of patients with Brugada Syndrome type abnormalities.

Conflicts of Interest

The authors declare no conflicts of interest regarding the publication of this paper.

References

- [1] Antzelevitch, C., Brugada, P., Borggrefe, M., Brugada, J., Brugada, R., Corrado, D., et al. (2005) Brugada Syndrome: Report of the Second Consensus Conference: Endorsed by the Heart Rhythm Society and the European Heart Rhythm Association. Circulation, 111, 659-670. https://doi.org/10.1161/01.CIR.0000152479.54298.51
- [2] Tamene, A., Sattiraju, S., Wang, K. and Benditt, D.G. (2010) Brugada-Like Electro-cardiography Pattern Induced by Severe Hyponatraemia. *Europace*, **12**, 905-907. https://doi.org/10.1093/europace/euq034
- [3] Darbar, D., Yang, T., Churchwell, K., Wilde, A.A. and Roden, D.M. (2005) Unmasking of Brugada Syndrome by Lithium. *Circulation*, 112, 1527-1531. https://doi.org/10.1161/CIRCULATIONAHA.105.548487
- [4] Vutthikraivit, W., Rattanawong, P., Putthapiban, P., Sukhumthammarat, W., Vathesatogkit, P., Ngarmukos, T. and Thakkinstian, A. (2018) Worldwide Prevalence of Brugada Syndrome: A Systematic Review and Meta-Analysis. *Acta Cardiologica Sinica*, 34, 267-277.
- [5] Aba, Y.T., Fresard, A., Gagneux-Brunon, A., Lutz, M.F., Cazorla, C., Lutch, F., et al. (2017) Brugada Syndrome Revealed by Intestinal Shigellosis in a Patient from Benin at Saint-Etienne University Hospital. Bulletin de la Société de Pathologie Exotique, 110, 250-253. https://doi.org/10.1007/s13149-017-0575-9
- [6] Grigorov, V., Goldberg, L. and Foccard, JP. (2004) Cardiovascular Complications of Acute Cocaine Poisoning: A Clinical Case Report. Cardiovascular Journal of South Africa, 15, 139-142.
- [7] Bonny, A., Tonet, J., Fontaine, G., Lacotte, J., Coignard, E., Duthoit, G., *et al.* (2008) Brugada Syndrome in Pure Black Africans. *Journal of Cardiovascular Electrophysiology*, **19**, 421-426. https://doi.org/10.1111/j.1540-8167.2007.01041.x
- [8] Brugada, R., Brugada, J., Antzelevitch, C., Kirsch, G.E., Potenza, D., Towbin, J.A., et al. (2000) Sodium Channel Blockers Identify Risk for Sudden Death in Patients with ST-Segment Elevation and Right Bundle Branch Block But Structurally Normal Hearts. Circulation, 101, 510-515. https://doi.org/10.1161/01.CIR.101.5.510
- [9] Kurita, T., Shimizu, W., Inagaki, M., Suyama, K., Taguchi, A., Satomi, K., et al. (2002) The Electrophysiologic Mechanism of ST-Segment Elevation in Brugada Syndrome. *Journal of the American College of Cardiology*, 40, 330-334. https://doi.org/10.1016/S0735-1097(02)01964-2
- [10] Dumaine, R., Towbin, J.A., Brugada, P., Vatta, M., Nesterenko, D.V., Nesterenko, V.V., et al. (1999) Ionic Mechanisms Responsible for the Electrocardiographic Phenotype of the Brugada Syndrome Are Temperature Dependent. Circulation Research, 85, 803-809. https://doi.org/10.1161/01.RES.85.9.803
- [11] Yalın, K., Gölcük, E., Bilge, A.K. and Kamil, K. (2012) Brugada Type 1 Electrocardiogram Unmasked by a febrile Statefollowing Syncope. *Türk Kardiyoloji Derneği Arşivi—Archives of the Turkish Society of Cardiology*, 40, 155-158. https://doi.org/10.5543/tkda.2012.01725
- [12] Lamelas, P., Labadet, C., Spernanzoni, F., Saubidet, L.C. and Alvarez, P.A. (2012) Brugada Electrocardiographic Pattern Induced by Fever. World Journal of Cardiology, 4, 84-86. https://doi.org/10.4330/wjc.v4.i3.84

[13] Kariyanna, P.T., Jayarangaiah, A., Hegde, S., Marmur, J.D., Wengrofsky, P., Jacoub, M., et al. (2018) Marijuana Induced Type I Brugada Pattern: A Case Report. American Journal of Medical Case Report, 6, 134-136. https://doi.org/10.12691/ajmcr-6-7-4