

ISSN Online: 2164-5280 ISSN Print: 2164-5213

Complications Associated with Autologous Fat Transfer: Case Report and Literature Review

Bryan Armando Morales Eslava¹, Carlos Emiliano García Cordova², Antoine Arturo Lagunes Gasca¹

¹Department of Surgery, Hospital Regional Petróleos Mexicanos Villahermosa, Tabasco, Mexico

How to cite this paper: Eslava, B.A.M., Cordova, C.E.G. and Gasca, A.A.L. (2024) Complications Associated with Autologous Fat Transfer: Case Report and Literature Review. *Modern Plastic Surgery*, **14**, 1-8. https://doi.org/10.4236/mps.2024.141001

Received: November 17, 2023 Accepted: January 9, 2024 Published: January 12, 2024

Copyright © 2024 by author(s) and Scientific Research Publishing Inc. This work is licensed under the Creative Commons Attribution International License (CC BY 4.0).

http://creativecommons.org/licenses/by/4.0/





Abstract

Undoubtedly, since its appearance, the interest and use of autologous fat transfer (AFT) as a breast reconstruction technique have been increasing, becoming one of the main surgical alternatives for aesthetic breast augmentation. This increase in its popularity has led to the development of new technologies to increase its efficacy and safety, however, it has inherently implied the inadequate use of this procedure, mainly when performed by unqualified medical personnel. We present the case of a patient with complications following a breast AFT for aesthetic purposes, performed by a general practitioner without a specialty in plastic and reconstructive surgery.

Keywords

Breast, Breast Reconstruction, Breast Surgery, Autologous Fat Transfer, Intramammary Abscess

1. Introduction

To talk about the first antecedent of the use of autologous fat transfer (AFT) as a breast reconstruction technique, we must go back to the past, more than 100 years ago, when Czerny [1], transferred a lipoma obtained from the waist of a patient to the breast, with the aim of restoring symmetry after a partial mastectomy. Later in 1987, Bircoll [2] pioneered the use of autologous fat injection into the breast for aesthetic purposes. Initially, as any innovation, this technique was controversial, so it required the intervention of societies specialized in the subject, which is why in 2007, the American Society of Plastic Surgeons (ASPS) created the "Fat Graft Task Force" to "conduct an evaluation on the safety and efficacy of autologous fat grafting, specifically in the breast, and make recommenda-

²Department of Surgery, Hospital Central Sur Petróleos Mexicanos, Mexico City, Mexico Email: bryanme@outlook.com

tions for future research" (Gutowski, 2009, p. 1) [3], publishing in 2009, a series of statements on the subject, although they did not recommend the use of TGA for breast augmentation, they affirmed that it could be considered for this purpose.

Undoubtedly, since its appearance, the interest and use of AFT have been increasing, becoming one of the main surgical alternatives for aesthetic breast augmentation. This increase in its popularity has led to the development of new technologies to increase its efficacy and safety, however, it has inherently implied the inadequate use of this procedure, mainly when performed by unqualified medical personnel. Having said this, we present the case of a patient with complications following a breast AFT for aesthetic purposes, performed by a general practitioner without a specialty in plastic and reconstructive surgery.

2. Clinical Case

A 41-year-old female presented to the emergency department with pain in both breasts accompanied by unquantified temperature elevation and dyspnea of 12 hours of evolution. As an important antecedent, she presents a history of autologous transfer of fat tissue to increase breast volume 7 days before hospital admission, being the donor site the abdominal wall fat, which was performed by an aesthetic physician. She had no other history of chronic diseases, drug addictions, allergies or oncological conditions (family or personal) and only had a surgical history of a cesarean section 4 years ago.

On clinical examination we found a female patient, with a height of 1.61 meters, weight 82 kilograms, a weight, calculated IMC of 32 (corresponding to Class I Obesity), vital signs of 92 beats per minute, 23 breaths per minute, body temperature of 37.3 Celsius, oriented, conscious, cooperative; on examination of the breasts, there was hyperemia, local increase in temperature, on palpation they were tense, triggering pain secondary to manipulation (**Figure 1**). In the abdomen, changes in color and induration of the fatty tissue donor site were observed (**Figure 2**).

With suspicion of soft tissue infection of the breast, hospitalization was decided, empirical antibiotic therapy was initiated within the first 4 hours of the in-hospital stay (considering the possibility of infection with gram-positive bacteria, intravenous Clindamycin was the antibiotic of choice, with a dose of 300 mg every 6 hours), and imaging studies were requested (simple tomography of the thorax and abdomen).

The CT scan showed liquid collections in soft tissues of both breasts with hydro-aerial level due to exogenous material and thickening of the surrounding subcutaneous cellular tissue (**Figure 3**). In both lung bases there are consolidation areas in posterior segments, with minimal pleural thickening due to liquid collection (**Figure 4**). In the abdominal wall there is an umbilical hernial defect of 30 mm and in the suprapubic region there is a subcutaneous collection of approximately 50×10 mm which corresponds to the donor site of fat tissue (**Figure 5**).

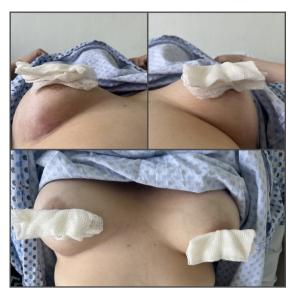

Figure 1. Clinical appearance of breasts on admission to the emergency department.

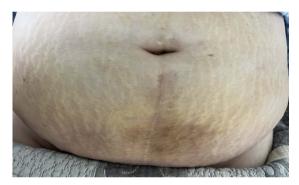

Figure 2. Donor site for the AFT procedure.

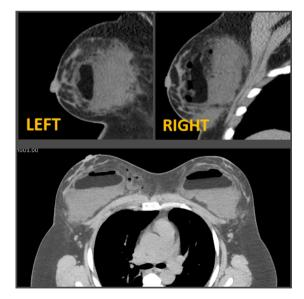

Figure 3. CT scan showing liquid collections in soft tissues of both breasts with hydro-aerial level due to exogenous material and thickening of the surrounding subcutaneous cellular tissue.

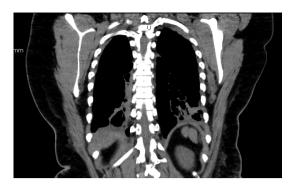

Figure 4. Lungs with minimal pleural thickening due to liquid collection.

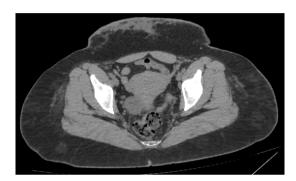

Figure 5. Suprapubic region with subcutaneous collection of approximately 50×10 mm which corresponds to the donor site of fat tissue.

Due to the clinical and imaging findings, it was decided to use interventional radiology by means of usg-guided drainage, obtaining 100 cc of fatty-pruritic content from the right breast and 80 cc of fatty-purulent content from the left breast. Part of the content obtained was sent to culture, obtaining 3 days later the development of Staphylococcus aureus, sensitive to Vancomycin, for which the treatment was adjusted. The pleural effusion was managed with conservative treatment, with an adequate clinical and imaging response and as the umbilical hernia was an incidental finding, with no relevance to her current condition, it was decided to treat it in a second surgical procedure, after preoperative preconditioning with follow-up in the general surgery outpatient clinic.

With the final diagnosis of intramammary abscess, the patient continued with in-hospital management for 1 week, a control breast ultrasound was performed in which no new intramammary collections were identified, and as she presented adequate evolution, it was decided to discharge her from the hospital with outpatient follow-up. During 3 months of follow-up, no clinical or imaging recurrences have been identified, being reported in the control breast ultrasound, and have been realized in the third month of follow up, findings corresponding to BI-RADS 2.

3. Discussion

Currently, the use of AFT has become popular as a surgical technique for recon-

structive and aesthetic purposes, because it is a less invasive procedure, with a faster recovery. However, inherently, this popularity leads to a disproportionate and inadequate use of this technique, being even performed by professionals not qualified for its use, which results in an inadequate preoperative evaluation of patients, resulting in complications that have a personal and social impact, as it puts at risk the health of the patient undergoing the procedure and increases the hospital expenses of public health systems that attend these complications.

There are a large number of original articles and meta-analyses in the international literature on AFT for breast augmentation, among which it is worth highlighting the one published in 2009 by the ASPS, which establishes the first statements on the subject by an organization qualified to make them. This article recognizes the use of AFT as an alternative for breast augmentation and, although they do not recommend it due to lack of solid clinical evidence. According to the recommendations of the ASPS Fat Graft Task Force, there is no evidence that specifically addressed patient selection (including age, weight, BMI, history of chronic diseases). Therefore, the only recommendation made was developed by consensus of the taskforce and is considered expert opinion, being this recommendation that, any patient who is considered as high risk for AFT to the breast should be initially evaluated with a baseline mammography, the characteristics for high-risk patients, according to the ASPS Fat Graft Task Force, are shown in **Table 1** [3]. In the case of our patient, even though she did not have any of these conditions, the fact that the procedure was performed by a general practitioner without a specialty in plastic and reconstructive surgery, means that there was not an adequate initial evaluation, and so any of these conditions could have been ignored.

Although the literature reviewed on AFT does not consider other preoperative risk factors, the authors consider that obesity should be taken into account as a risk factor for postoperative complications, in the case of our patient as a risk factor for surgical site infection, intramammary abscess, and pleural effusion. A large study, published in 2023, that analyzed information from the American College of Surgeons National Surgical Quality Improvement database from 2012 to 2018, including all patients from 9 surgical specialties (general, gynecology, neurosurgery, orthopedics, otolaryngology, plastic, thoracic, urology, and vascular) demonstrated that, compared with normal-weight patients, overweight and obese patients in classes I, II, and III had higher adjusted odds of developing infection, venous thromboembolism, and renal complications [4].

There has been much controversy regarding the increased risk of developing breast cancer associated with the use of AFT as a technique of breast augmentation, justifying this risk to the pro-inflammatory state that can generate the increase in local fat and increased estrogen production by aromatases present in

Table 1. High-risk patients characteristics [3].

Consider High-Risk Patients, Any Patient with a History of:

- Presence of BRCA-1 or BRCA-2 gene
- Personal or familiar history of breast cancer

the fatty tissue and the need for an adequate imaging post-operative follow up. In this scenario, the ASPS Fat Graft Task Force does not issue any recommendation stating that there is no evidence that strongly suggests that AFT interferes with breast cancer detection [3], however, some authors recommend that, in addition to the baseline mammogram, patients undergoing AFT should undergo a post-procedure imaging follow-up, being the mammogram screening the best option [5] [6]. Nonetheless, the times at which this follow-up should be performed have not been standardized. In our patient a control breast ultrasound was performed 3 months after the complication presented, with findings corresponding to BI-RADS 2, and a control mammography is expected to be performed at 6 months of follow-up.

There is a need for standardized classification system for complications associated with autologous fat transfer, in order to directly address the causes of each one of them, thus improving the processes of prevention and management of these complications, the authors propose the division of the complications associated with TGA based on their severity, into major and minor complications, this according to their impact on quality of life, short-term and medium-term prognosis and health care system expenditure, this proposal is shown in **Table 2**. But as the literature on the subject is limited, future research is imperative to establish a universally accepted categorization framework. While according to the time of appearance we can divide them into early complications (occurring within 4 weeks after the procedure) and late complications (occurring past the first 4 weeks after the procedure) [7].

Concerning to the Staphylococcus Aureus present in the culture of the mammary abscess, a 2023 JAMA Surgical Site Infection Prevention Review, states that approximately 70% to 95% surgical site infections are caused by the patient's endogenous flora, being the most common organisms Staphylococcus aureus, coagulase-negative Staphylococcus, and Escherichia coli. The same literature recognizes modifiable and nonmodifiable factors associated with surgical site infections, patient-related and operation-related, showing that our patient had multiple risk factors for presenting an infection associated with the procedure [8]. The authors recommend that these risk factors should be taken into account when selecting patients for AFT or any other surgical procedure, as it has a direct impact on the patient's health, functionality and the final aesthetic result.

 Table 2. Complications associated with autologous fat transfer.

Major	Minor
• Surgical site infection (donor or grafted) • Abscess	Palpable cysts
	• Seroma
	• Unsatisfactory results
• Hematoma	Radiological Changes
• Fat necrosis	- Fatty cysts
• Fat Embolism	- Calcifications

Within the existing meta-analyses, it is worth highlighting 2, those published by Mathias Ørholt and Yingjie Wu, the first published in 2020 and the second in 2021, both standing out for the methodology performed. The first meta-analysis is outstanding because it only included studies that reported on at least 10 consecutive patients undergoing bilateral breast augmentation with fat grafting or fat grafting after bilateral breast implant removal, patients were included only if they received fat grafting as the only treatment modality and studies that reported on patients with breast cancer, congenital deformities, unilateral hypoplasia or patients receiving fat grafting as an adjunct to breast augmentation with implants were excluded. This adequate patient selection is important because it adequately assesses the risk of complications after AFT breast augmentation, and the result presented is less biased because it is a nonmixed patient population [9].

The second study is notable for the number of the population included, being the meta-analysis that has analyzed the most studies on the subject; including not only patients with initially healthy breasts, but also patients with micromasty, Poland's syndrome, tuberous breast deformity and atrophic breasts. Although there is diversity in the characteristics of the population studied, this same diversity helps us to identify more broadly the variables that exist in patients prone to complications [10].

Both meta-analyses conclude that the use of AFT as a breast augmentation technique is safe, with a low complication rate, however, they emphasize that proper patient selection and preoperative preparation is essential, but rarely performed.

4. Conclusion

Any surgical procedure carries an inherent risk. However, the probability of complications is lower if there is an adequate pre-operative assessment performed by a qualified surgeon. In the specific case of autologous fat transfer is still a technique that, although it has been perfected over the years, is still under development and, the presented case demonstrates the importance of aesthetic and reconstructive surgeries performed only by a certified plastic surgeon.

Conflicts of Interest

The authors declare no conflicts of interest regarding the publication of this paper.

References

- [1] Li, Y., Wang, X., Thomsen, J.B., Nahabedian, M.Y., Ishii, N., Rozen, W.M., Long, X. and Ho, Y.S. (2020) Research Trends and Performances of Breast Reconstruction: A Bibliometric Analysis. *Annals of Translational Medicine*, 8, Article 1529. https://doi.org/10.21037/atm-20-3476
- [2] Bircoll, M. (1987) Cosmetic Breast Augmentation Utilizing Autologous Fat and Liposuction Techniques. *Plastic and Reconstructive Surgery*, **79**, 267-271.

https://doi.org/10.1097/00006534-198702000-00022

- [3] Gutowski, K.A. and ASPS Fat Graft Task Force (2009) Current Applications and Safety of Autologous Fat Grafts: A Report of the ASPS Fat Graft Task Force. *Plastic* and *Reconstructive Surgery*, 124, 272-280. https://doi.org/10.1097/PRS.0b013e3181a09506
- [4] Madsen, H.J., Gillette, R.A., Colborn, K.L., Henderson, W.G., Dyas, A.R., Bronsert, M.R., Lambert-Kerzner, A. and Meguid, R.A. (2023) The Association between Obesity and Postoperative Outcomes in a Broad Surgical Population: A 7-Year American College of Surgeons National Surgical Quality Improvement Analysis. Surgery, 173, 1213-1219. https://doi.org/10.1016/j.surg.2023.02.001
- [5] Coleman, S.R. and Saboeiro, A.P. (2007) Fat Grafting to the Breast Revisited: Safety and Efficacy. *Plastic and Reconstructive Surgery*, 119, 775-787. https://doi.org/10.1097/01.prs.0000252001.59162.c9
- [6] Kamakura, T. and Ito, K. (2011) Autologous Cell-Enriched Fat Grafting for Breast Augmentation. Aesthetic Plastic Surgery, 35, 1022-1030. https://doi.org/10.1007/s00266-011-9727-7
- [8] Ørholt, M., Larsen, A., Hemmingsen, M.N., Mirian, C., Zocchi, M.L., Vester-Glowinski, P.V. and Herly, M. (2020) Complications after Breast Augmentation with Fat Grafting: A Systematic Review. *Plastic and Reconstructive Surgery*, 145, 530e-537e. https://doi.org/10.1097/PRS.00000000000006569
- [9] Seidelman, J.L., Mantyh, C.R. and Anderson, D.J. (2023) Surgical Site Infection Prevention: A Review. *JAMA*, 329, 244-252. https://doi.org/10.1001/jama.2022.24075
- [10] Wu, Y., Hu, F., Li, X. and Yin, G. (2021) Autologous Fat Transplantation for Aesthetic Breast Augmentation: A Systematic Review and Meta-Analysis. *Aesthetic Surgery Journal*, 41, NP402-NP429. https://doi.org/10.1093/asj/sjaa364