

ISSN Online: 2168-5460 ISSN Print: 2168-5452

Solitary Neurofibroma of External Aural Canal

Ciré Ndiaye^{1*}, Mame Sanou Diouf², Abdoulaye Dieye¹, Souleymane Maiga¹, Houra Ahmed¹, Aminata Mbaye¹, Moustapha Ndiaye¹, Hussein Younes³, Evelyne Siga Diom³, Abdourahmane Tall¹

¹Department of Otolaryngology-Head and Neck Surgery, Fann Teaching Hospital, Dakar, Senegal

How to cite this paper: Ndiaye, C., Diouf, M.S., Dieye, A., Maiga, S., Ahmed, H., Mbaye, A., Ndiaye, M., Younes, H., Diom, E.S. and Tall, A. (2023) Solitary Neurofibroma of External Aural Canal. *International Journal of Otolaryngology and Head & Neck Surgery*, 12, 444-448.

https://doi.org/10.4236/ijohns.2023.126047

Received: October 2, 2023 Accepted: November 27, 2023 Published: November 30, 2023

Copyright © 2023 by author(s) and Scientific Research Publishing Inc. This work is licensed under the Creative Commons Attribution International License (CC BY 4.0).

http://creativecommons.org/licenses/by/4.0/





Abstract

Neurofibroma is a benign tumor of the connective tissue of the peripheral nerves, developed mainly at the endoneurium. The most common localizations are the extremities of the limbs and the head and neck region. Neurofibromas are often associated with neurofibromatosis type 1. An isolated localization in the auditory canal is exceptional. We report the case of a 45-year-old female patient presenting with a neurofibroma of the auditory canal which had previously caused hearing loss. Examination revealed a tissue mass firm, painless and covered with normal skin obstructing the external auditory canal. The patient's skin examination revealed no café-au-lait spots. A CT scan of the ear showed a hypodense tissue mass. Surgical removal via the ear canal gave good results. In conclusion, an isolated neurofibroma of the external auditory canal is a rare benign tumor with a good prognosis. The surgical approach depends on the exact location of the mass and the surgeon's experience.

Keywords

Tumor, Ear External Canal, Hearing Loss

1. Introduction

Neurofibromas are benign tumours of the connective tissue of peripheral nerves, arising mainly of the endoneurium [1]. The most common localizations are the extremities of the limbs and the head and neck region [2]. In the facial region, the mandible is the most common site of occurrence [3] [4]. Neurofibromas of the external auditory canal are rare [5]. It is often associated with neurofibromatosis type 1 (NF1) [6] [7]. Neurofibromatosis is one of the most commun ge-

²Department of Otolaryngology-Head and Neck Surgery, Idrissa Pouye General Hospital, Dakar, Senegal

³Department of Otolaryngology-Head and Neck Surgery, Paix Hospital, Ziguinchor, Senegal Email: *cirendiaye@yahoo.fr

netic disorders transmitted in an autosomal dominant fashion affecting more than 1 out of 3000 individuals caused due to deletions, insertions, or mutations. In neurofibromatosis type 1 gene is located in the pericentromeric region on chromosome 17 [8]. Isolated neurofibromas are called solitary neurofibromas. It is rarely described in the literature. Most reported cases are associated with NF1.

Our aim was to use this case report to discuss the rarity and difficulty of diagnosis and treatment to the neurofibromas of the external auditory canal.

2. Case Report

A 45-year-old female patient presented with complaints of right hearing loss accompanied by tinnitus and otalgia. She had noticed the presence of a swelling in her right ear that had been progressing over the course of three years. Examination revealed a tissue mass firm, painless and covered with normal skin obstructing the right external auditory canal. Skin examination was normal, with no café-au-lait spots. An ear CT scan indicated the presence of a hypodense tissue mass filling the external auditory canal without bone destruction. Pure tone audiometry showed conductive hearing loss of 35 dB.

The mass was surgically removed, through the canal approach, under general anaesthesia. The tumour appeared white upon contact with the cartilaginous duct (Figure 1). The postoperative period was uneventfull. Pathological examination revealed a neurofibroma characterized by a tumor proliferation consisting of bundles of fairly regular, spindle-shaped cells. Their cytoplasm is eosinophilic and their nuclei elongated with tapered ends (Figure 2). After three years of follow up, there has been no recurrence.

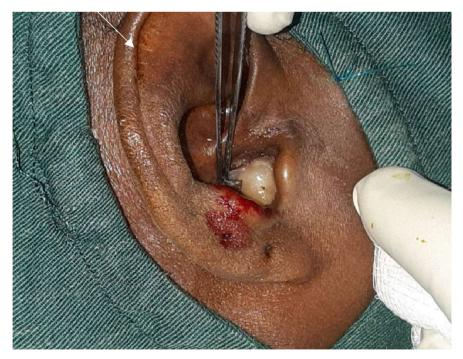

Figure 1. Well-limited white mass after exposure.

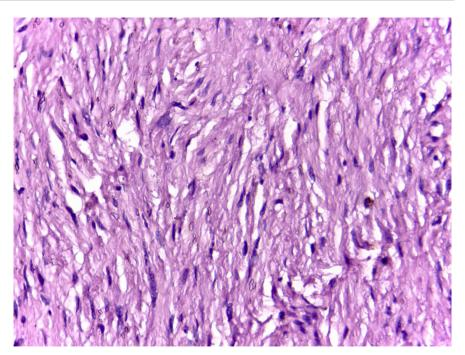

Figure 2. Hematoxyline eosin ×200. Image showing a tumor proliferation consisting of bundles of fairly regular, spindle-shaped cells. Their cytoplasm is eosinophilic and their nuclei elongated with tapered ends.

3. Discussion

Neurofibromas are benign tumors of the connective tissue of peripheral nerves, arising mainly of the endoneurium [1]. The mandible is the most common site in the facial region [3] [4]. Neurofibromas of the external auditory canal are rare [5]. It may be isolated or occur in the context of neurofibromatosis type I [6] [7] [8]. Isolated neurofibromas are called solitary neurofibromas.

Ear canal neurofibromas can develop on the auricular branch of the X or branches of the VIIth and IXth pairs of cranial nerves [9]. The nerves are responsible for innervation of the auditory canal. Alyono reports a series of 4 patients with neurofibromas of the ear developed on the facial nerve. Of these, 3 presented with preoperative facial paralysis. About this situation, the author recommends imaging before the biopsy, and underlines the therapeutic dilemma of preserving the facial nerve [10].

Neurofibromas are most commonly found in males aged between 14 and 45 years [3]. However, in the ear, the female sex seems to be more affected: 4 out of 7 reported cases are female [5]-[9]. Our patient was a young woman aged 45.

Clinicals signs are non-specific, but conductive hearing loss is consistently reported in all cases [5] [6] [8] [9]. The hearing threshold typically range between 30 and 40 dB and depends on the degree of ear canal obstruction [9]. A CT scan reveals a heterogeneous contrast-enhanced tissue mass that is not specific to neurofibroma. The diagnosis is obtained by histological examination after biopsy. In our case, we removed the mass straight away, as it was mobile and well limited. In addition, we live in a poor country, and it is often the patients

who pay directly for medical care.

Complete and large surgical excision without causing postoperative functional loss is the treatment of choice for neurofibromas, because recurrence is possible [5] [11] [12]. The retroauricular approach is the most commonly used because the scar behind the ear is more esthetic. We preferred the canal approach, which was easier and quicker, with fewer sutures. Dissection was facilitated by the use of a stripper.

In pediatric NF1 patients, complete or near complete excision of the neurofibromas ensures recurrence rates of <20% and 40%, respectively, whereas subtotal resection (removal of 90% or less) leads to a recurrence rate of >60% [13]. We therefore believe that isolated neurofibromas may have a better prognosis than neurofibromas occurring in the context of NF1. Cases of malignant degeneration have been described in the literature [1] [14]. The possibility of recurrence and malignant degeneration requires a long term follow up of patients.

4. Conclusion

Solitary neurofibromas in the external auditory canal are rare. Preoperative diagnosis is difficult, as symptoms are non-specific. The histological result often comes as a surprise to the surgeon.

Informed Consent

Informed consent was obtained from the patient to report this case.

Conflicts of Interest

The authors declare no conflicts of interest regarding the publication of this paper.

References

- [1] Ferner, R.E. and O'Doherty, M.J. (2002) Neurofibroma and Schwannoma. *Current Opinion in Neurology*, **15**, 679-684. https://doi.org/10.1097/01.wco.0000044763.39452.aa
- [2] Tall, A., N'diaye, C., Diom, E.-S. and Thiam, I. (2015) Solitary Neurofibroma Originating from the Posterior Nasal Septum: Transnasal Endoscopic Resection European Annals of Otorhinolaryngology. *Head and Neck Diseases*, 132, 223-225. https://doi.org/10.1016/j.anorl.2015.03.001
- [3] Poupard, R.J. and Mintz, S. (1997) Solitary Intrabony Neurofibroma of the Maxilla. *Journal of Oral and Maxillofacial Surgery*, 55, 768-772. https://doi.org/10.1016/S0278-2391(97)90596-6
- [4] Ellis, G.L., Abrams, A.M. and Melrose, R.J. (1977) Intraosseous Neural Sheath Neoplasms of the Jaws. *Oral Surgery*, 44, 731-743. https://doi.org/10.1016/0030-4220(77)90383-8
- [5] Kamath, P.M., Shenoy, V.S., Deviprasad, D. and Lobo1, F.D. (2016) Neurofibroma of External Auditory Canal: An Unusual Differential Diagnosis of Aural Polyp. *In*dian Journal of Otology, 22, 1. https://doi.org/10.4103/0971-7749.176504
- [6] Gür, O.E., Öztürk, M.T., Ensaria, N., et al. (2017) Plexiform Neurofibroma: An Un-

- common Cause of Conductive-Type Hearing Loss. *Acta Oto-Laryngologica Case Reports*, **2**, 81-85. https://doi.org/10.1080/23772484.2017.1316174
- [7] Geller, M. and Junior, L.G.D. (2009) Plexiform Neurofibroma in the Ear Canal of a Patient with Type I Neurofibromatosis. *Brazilian Journal of Otorhinolaryngology*, **75**, 158. https://doi.org/10.1016/S1808-8694(15)30849-1
- [8] Shirol, S.S., Kodaganur, S., Dani, A.A. and Bhagwa, P.V. (2015) Dumbbell-Shaped Neurofibroma over the External Ear. *Journal of Cutaneous and Aesthetic Surgery*, 8, 175-177. https://doi.org/10.4103/0974-2077.167285
- [9] Satar, B., Hıdır, Y., Aşık, M.B., Aydın, Ü. and Gerek, M. (2016) Neurofibroma around the Ear Canal: Report of Three Cases. *The Journal of International Advanced Otology*, **12**, 194-198. https://doi.org/10.5152/iao.2016.1858
- [10] Alyono, J.C., Corrales, C.E., Gurgel, R.K., Blevins, N. and Jackler, R.K. (2014) Facial Nerve Schwannomas Presenting as Occluding External Auditory Canal Masses: A Therapeutic Dilemma. *Otology & Neurotology*, 35, 1284-1289. https://doi.org/10.1097/MAO.0000000000000398
- [11] Ghosh, S.K., Chakraborty, D., Ranjan, R., et al. (2008) Neurofibroma of the External Ear—A Case Report. *Indian Journal of Otolaryngology and Head & Neck Surgery*, **60**, 289-290. https://doi.org/10.1007/s12070-008-0097-7
- [12] Minoda, R., Ise, M., Murakami, D., *et al.* (2012) Surgical Removal of Diffuse-Type Neurofibroma Involving the Auditory External Canal in a Patient with Neurofibromatosis Type 1. *The Journal of International Advanced Otology*, **8**, 497-502.
- [13] Needle, M.N., Cnaan, A., Dattilo, J., et al. (1997) Prognostic Signs in the Surgical Management of Plexiform Neurofibroma: The Children's Hospital of Philadelphia Experience, 1974-1994. *The Journal of Pediatrics*, **131**, 678-682. https://doi.org/10.1016/S0022-3476(97)70092-1
- [14] Carstons, H.B. and Schrot, R.G. (1969) Malignant Transformation of a Benign Encapsulated Neurilemmoma. *American Journal of Clinical Pathology*, 51, 144-149. https://doi.org/10.1093/ajcp/51.1.144