

http://www.scirp.org/journal/ojmn ISSN Online: 2163-0585

ISSN Print: 2163-0569

Intracranial Intermediate-Grade Melanocytic Neoplasm: Case Report Associated with Nevus of Ota

Dorothy Sze Wing Hung, Calvin Hoi Kwan Mak*, Fung Ching Cheung

Department of Neurosurgery, Queen Elizabeth Hospital, Hong Kong, China Email: *mhk349@ha.org.hk

How to cite this paper: Hung, D.S.W., Mak, C.H.K. and Cheung, F.C. (2017) Intracranial Intermediate-Grade Melanocytic Neoplasm: Case Report Associated with Nevus of Ota. *Open Journal of Modern Neurosurgery*, **7**, 65-74.

https://doi.org/10.4236/ojmn.2017.73008

Received: June 2, 2017 Accepted: July 2, 2017 Published: July 5, 2017

Copyright © 2017 by authors and Scientific Research Publishing Inc. This work is licensed under the Creative Commons Attribution International License (CC BY 4.0).

http://creativecommons.org/licenses/by/4.0/





Abstract

Melanocytic lesions of the CNS are rare tumours originating from melanocytes that are present in the leptomeninges. They consist of a spectrum of pigmented tumours ranging from melanocytoma to melanoma. A small group of these tumours have histopathological features between those of a benign melanocytoma and a malignant melanoma; these present as intermediate grade melanocytic neoplasms. Naevus of Ota is a blue hyperpigmented dermal lesion characterized by increased number of melanocytes in the distribution of ophthalmic and maxillary divisions of the trigeminal nerve. The association of an intracranial intermediate-grade melanocytic neoplasm with a nevus of Ota is extremely rare, with only 2 cases reported in the literature to date. As a result, their behavior and progression are still poorly understood. We present the first case of a familial naevus of Ota associated with intermediate-grade melanocytic neoplasm.

Keywords

Melanocytic Neoplasm, Leptomeninges, Nevus of Ota

1. Case Report

A 50-year-old female with good past health presented to Queen Elizabeth Hospital on $7^{\rm th}$ April, 2016, with fall and left side weakness.

Upon presentation, her vitals were stable. She was fully conscious and orientated, with right side pupil measuring 4 mm and left side 3 mm. There was no deficit of other cranial nerves. She suffered from dense left hemiplegia without sensory deficit. Plain computer tomography (CT) of brain demonstrated a 4 cm right temporal hyperdense lesion with local mass effect (Figure 1).

Emergency craniotomy and gross total excision of the lesion were performed.

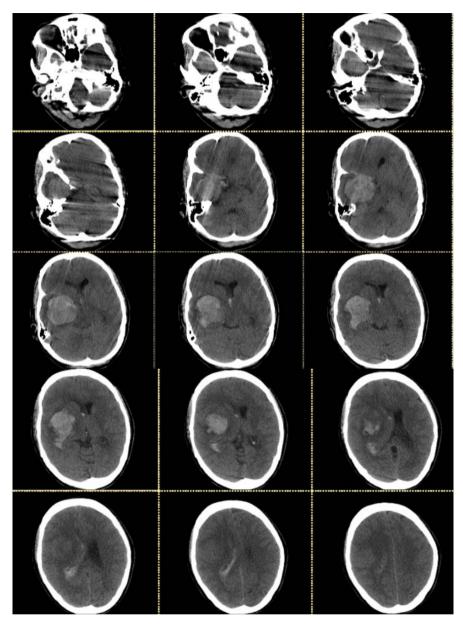

Figure 1. CT brain upon admission showing right temporal haemorrhage.

Intraoperative findings were suggestive of a pigmented lesion with haemorrhage, displacing the right internal carotid artery, right middle cerebral artery, and right third nerve.

Histopathological examination later revealed features of a melanocytic proliferation with worrisome histologic features including elevated mitosis and focal atypia, but no necrosis or anaplasia. Final pathological diagnosis was intermediate grade melanocytic neoplasm. On immunohistochemistry the tumour cells showed diffuse and strong positivity for HMB45 and patchy expression of S-100 protein. BRAF gene mutation was negative.

A detailed head-to-toe physical examination showed a left eyebrow pigmented naevus in the distribution of cranial nerve V1, which has been present without change for many years. There were no other suspicious melanocytic lesions. The

patient had no family history of melanoma.

In view of the intracranial findings, an incisional biopsy of the eyebrow lesion was performed. The final pathology was dermal dendritic melanocytosis, which can be compatible with the diagnosis of naevus of Ota.

The patient further underwent whole body PET-CT and CT angiography of the brain. Both showed unremarkable findings.

Upon further questioning, the patient revealed that her 21-year-old son also has a similar left eyebrow pigmented lesion, which has been present for 3 years with no change in appearance. He had unremarkable past medical history. We performed an MRI of the brain for him, which was unremarkable.

Following the operation, the patient had transient right third nerve palsy (Figure 2), which spontaneously resolved at 3 months. Follow up MRI brain showed no recurrence at 4 months and 8 months after operation (Figure 3). Upon follow up at the outpatient clinic 8 months post operatively, she had no neurological deficit, and has returned to work full-time as a hospital janitor.

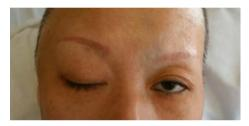

Figure 2. Patient with left naevus of Ota involving the distribution of the first (V1) branch of the trigeminal nerve. Post-operative 3rd nerve palsy is seen.

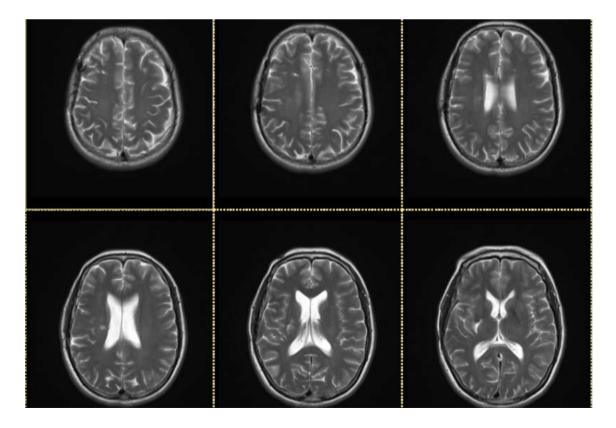

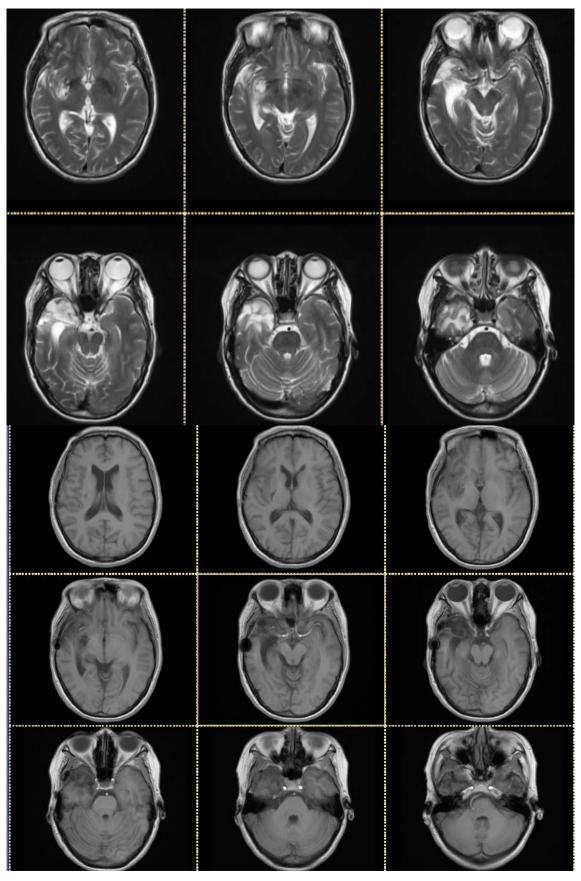

Figure 3. Follow up MRI 8 months post-operatively.

2. Discussion

Melanocytes are of neural crest in origin. Melanocytic neoplasm of the CNS associated with naevus of Ota is a rare disease. The naevus of Ota is a blue pigmented lesion that involves unilateral skin or mucous membranes in areas supplied by the trigeminal nerve [1]. It is thought to develop when migration of melanoblasts is arrested at the dermis instead of the dermoepidermal junction. It has been speculated that intracranial melanocytoma associated with the naevus of Ota both originate from melanocytes derived from the neural crest.

Primary CNS melanocytic tumours represent a spectrum of disease from well-differentiated melanocytoma to malignant melanoma. These are rare tumours with an estimated incidence 0.9 per 10 million for melanocytomas and 0.5 cases per 10 million for primary malignant melanomas [2]. They are most commonly intracranial, but can involve the spinal column, where they are most often intradural and extramedullary [3]. A small group of these tumours have histopathological features between those of a benign melanocytoma and a malignant melanoma; these are labeled as intermediate grade melanocytic neoplasm [4].

3. Literature Review

Review of the literature revealed that melanocytoma and intermediate grade melanocytic lesions can recur as malignant melanoma despite complete excision [5] [6]. This supports the previously proposed theory of melanocytoma, intermediate grade melanocytic neoplasm, and malignant melanoma as a continuous spectrum of disease, rather than each being a separate disease entity. With this knowledge, it is important to review these three diagnoses in conjunction with a naevus of Ota.

Literature search via Pubmed and EMBASE revealed 11 previous cases of melanocytoma and 2 cases of intermediate grade melanocytic neoplasm to date, and at least 11 cases of melanoma have been reported in conjunction with naevus of Ota (Table 1).

All reported cases of melanocytoma were ipsilateral to the naevus of Ota, where occasionally intermediate grade melanocytic neoplasms and melanoma have been found to occur contralateral to the cutaneous lesion. The reason for this is still largely unknown. We hypothesize that intracranial lesions that develop contralateral to the naevus of Ota may represent a more aggressive lesion and a different disease entity with higher risks of malignant transformation.

Management and outcome

Literature search showed that treatment options for patients with melanocytoma, intermediate grade melanocytic neoplasms, and melanomas were heterogeneous, with no established consensus. In most cases, patients underwent surgical excision, with a few cases also receiving radiotherapy or chemotherapy.

There have been few publications on the treatment of these neoplasms. Rades and colleagues published one of the more substantiated studies in 2004. The retrospective review of 89 meningeal melanocytomas showed that the five-year-survival rate was 100% in patients who received complete resection, but only

Table 1. (a) Melanocytoma occurring in conjunction with a naevus of Ota, (b) Intermediate grade melanocytic neoplasm occurring in conjunction with a naevus of Ota, (c) Malignant melanoma occurring in conjunction with a naevus of Ota.

(a)

Author/Year	Age/sex	Naevus of	f Ota Site of intrac	ranial lesion	Presenting sympto	ms Exc	ision	RT/chem	o Outcome
Botticelli 1983 [7]	43/F	Left	Leftmeck	tel's cave.	Left CN4 palsy, le ptosis, enophthaln	117	otal	Yes/No	Recur 2 years later, subtotal excision + RT. No more recurrence
Moon WS 1992 [8]	53/M	Right	Right parie	-	Right hemiparesi	is, To	otal	No/No	Recurred
Piercecchi-Marti 2002	25/M	Right	Right from	itoparietal	Strabismus, headad	117	otal	No/No	No recurrence
Rahimi 2003 [10]	17/M	Left	Left p	arietal	Headache, blindn	ess To	otal	No/No	N/A
Rutten 2005 [11]	37/F	Right	Right olfac	tory groove	Headache, loss visual acuity		otal	No/No	Multifocal recurrence, total excision → RT. No more recurrence
Hino K 2005 [12]	75/F	Right	Right anter process, in	rior clinoid ntraorbital	Decreased vision, disturbed consciousness		rtial	No/No	No recurrence (but apallic state)
Hao Pan 2011 [13]	36/M	Right	t Right caver	nous sinus	Headache, ptosis		total	Yes/No	No recurrence
Wu C 2011 [14]	36/M	Right	Right cave	nous sinus	N/A	To	otal	No/No	N/A
Munoz-hidalgo 2014 [15]	15/M	Right	t Right to	emporal	Headache, vomiti	, vomiting Total		No/No	No recurrence
Hongxu Chen 2015 [16]	20/F	Left	Left cer hemis	ebellar phere	Headache	Te	otal	No/No	N/A
Mohammad Samadian 2015 [17]	19/M	Left	Left te	mporal	Seizure	To	otal	No/No	No recurrence
				(b)					
Author/Year A	ge/sex N	aevus of O	ta Site of intracrani	al lesion Pre	esenting symptoms I	ExcisionRT	'/chen	10	Outcome
Marta Navas 2009 [18]	25/M Right		Right tempo	oral I	Right CN3 palsy	3 palsy Total No			ost-op due to malignant
Shin 2015 [19]	54/E								
	56/F	Right	Left tempo	ral He	adache, confusion	Total Y	es/No		No recurrence
	30/ F	Right	Left tempo	ral He	adache, confusion	Total Y	es/No		
Author/Year	Age/sex	Naevus S	Left tempo Site of intracranial lesion	(c)	adache, confusion	Total Y)	
Author/Year Enriquez 1973 [20]		Naevus S	Site of intracranial	(c)	· · · · · · · · · · · · · · · · · · ·		n RT/)	No recurrence
	Age/sex	Naevus S	Site of intracranial lesion	(c) Presen	iting symptoms	Excision	n RT/o	chemo o/No	No recurrence Outcome
Enriquez 1973 [20]	Age/sex	Naevus S of Ota N/A Left	Site of intracranial lesion Pineal, meningeal	(c) Presen Headache, ir Headache,	nting symptoms N/A ncontinence, left CN2	Excision No	No Ye	chemo o/No	No recurrence Outcome Death Mass similar with no
Enriquez 1973 [20] Sang DN 1977 [21]	Age/sex 43/M 58/M	Naevus S of Ota N/A Left	Site of intracranial lesion Pineal, meningeal Right frontal Left parietal,	(c) Presen Headache, ir Headache,	N/A ncontinence, left CN: palsy CN6 palsy, nausea,	Excision No No Total	No RT/o	chemo o/No s/No pro	Outcome Death Mass similar with no ogression 6 months later
Enriquez 1973 [20] Sang DN 1977 [21] Horsey 1980 [22]	Age/sex 43/M 58/M 37/F	Naevus S of Ota N/A Left	Site of intracranial lesion Pineal, meningeal Right frontal Left parietal, left temporal bone	(c) Presen Headache, ir Headache, Pa Disturbed	nting symptoms N/A ncontinence, left CN palsy CN6 palsy, nausea, vomiting	Excision No No Total (parietal	No Yee	chemo D/No s/No pro s/No	Outcome Death Mass similar with no ogression 6 months later No recurrence
Enriquez 1973 [20] Sang DN 1977 [21] Horsey 1980 [22] Sagar HJ 1983 [23]	Age/sex 43/M 58/M 37/F 23/F	Naevus of Ota N/A Left Left Right Left	Site of intracranial lesion Pineal, meningeal Right frontal Left parietal, left temporal bone Right temporal	Presen Headache, ir Headache, Pa Disturbed	N/A ncontinence, left CN/palsy CN6 palsy, nausea, vomiting rtial seizure consciousness, left	Excision No No Total (parietal	No Ye Ye No I No	chemo D/No s/No pro pro pro pro pro pro pro p	Outcome Death Mass similar with no ogression 6 months later No recurrence
Enriquez 1973 [20] Sang DN 1977 [21] Horsey 1980 [22] Sagar HJ 1983 [23] Kubato 1988 [24] Hartmann LC 1989	Age/sex 43/M 58/M 37/F 23/F 77/M	Naevus of Ota N/A Left Left Right Left	Site of intracranial lesion Pineal, meningeal Right frontal Left parietal, left temporal bone Right temporal	(c) Presen Headache, ir Headache, Pa Disturbed he Headache	N/A ncontinence, left CN: palsy CN6 palsy, nausea, vomiting rtial seizure consciousness, left emiparesis	Excision No Total (parietal Total Subtota	No Ye No N	chemo b/No s/No pro s/No b/No b/Yes	Outcome Death Mass similar with no ogression 6 months later No recurrence No recurrence Death 3 weeks post op Recur 6 months later. oserve. FU 1 year post op

Continued

Wang J 2013 [28]	52/F	Left	Left temporal	Recurrence of previous melanoma on MRI (16 months post-op)	Total	No/No	No recurrence
Wang J 2013 [28]	33/F	Left	Left tentorium cerebelli	Headache, left facial numbness	Total	No/No	No recurrence
Bharat Guthikonda 2015 [29]	32/F	Left	Right frontotemporal	Left side numbness	Total	No/No	N/A

46% in those whose resection was incomplete. However, the survival rate improved to 100% in patients with incomplete resection and adjunct radiation therapy. Based on this, they concluded that complete tumor resection is the best therapeutic option, and in cases of incomplete resection, radiotherapy should be considered [30].

A retrospective review published by Rodriguez Y in 1992 on 81 cases of primary solitary intracranial melanoma also showed similar improved survival (19.6 \pm 2.3 months) in patients with complete removal of the tumour than patients undergoing partial removal or biopsy (9.3 \pm 2.4 months). Patients who were not operated had a shorter survival than both surgical subgroups of patients [31].

Unfortunately, based on the above literature review, follow up data for patients with naevus of Ota and CNS melanocytic neoplasm is lacking and heterogeneous. However, from the limited evidence available, we can conclude that recurrence and even metastasis of the previously thought to be benign melanocytoma is not uncommon. Therefore, follow up with regular imaging is important.

4. Conclusions

Primary CNS intermediate grade melanocytic neoplasm and concomitant nevus of Ota have been rarely reported. This is the third reported case in literature so far. It is made more unique due to the fact that this is the first reported case in which a familial naevus of Ota occurs together with an intracranial melanocytic lesion.

There is no standard treatment protocol for intermediate grade melanocytic neoplasm occurring simultaneously with a Nevus of Ota. Based on data extrapolated from treatment for meningeal melanocytoma and primary intracranial melanoma, we propose that complete surgical excision should be considered as the best therapeutic option. Close monitoring with imaging of patients with intermediate grade melanocytic neoplasm post-operatively is important.

References

- [1] Ota, M. (1939) Nevus Fusco-Caeruleus-Ophthalmo-Maxillaris. *The Japanese Journal of Dermatology*, **46**, 369.
- [2] Liubinas, S.V., Maartens, N. and Drummond, K.J. (2010) Primary Melanocytic Neoplasms of the Central Nervous System. *Journal of Clinical Neuroscience*, **17**, 1227-1232. https://doi.org/10.1016/j.jocn.2010.01.017

- [3] Jaiswal, S., Vij, M., Tungria, A., Jaiswal, A.K., Srivastava, A.K. and Behari, S. (2011) Primary Melanocytic Tumors of the Central Nervous System: A Neuroradiological and Clinicopathological Study of Five Cases and Brief Review of Literature. *Neurology India*, 59, 413-419. https://doi.org/10.4103/0028-3886.82758
- [4] Brat, D.J., Giannini, C., Scheithauer, B.W. and Burger, P.C. (1999) Primary Melanocytic Neoplasms of the Central Nervous Systems. *The American Journal of Surgical Pathology*, 23, 745-754. https://doi.org/10.1097/00000478-199907000-00001
- [5] Abeygunaratne, R., Roberts, G., Gunawardena, L., Joseph, J. and Dawson, T. (2008) Final Diagnosis—Primary CNS Melanocytic Tumor of Intermediate Type Progressing to Metastatic Melanoma. University of Pittsburgh, Pittsburgh.
- [6] Wang, F., Qiao, G., Lou, X., Song, X. and Chen, W. (2010) Malignant Transformation of Intracranial Meningeal Melanocytoma. Case Report and Review of the Literature. *Neuropathology*, 31, 414-420. https://doi.org/10.1111/j.1440-1789.2010.01160.x
- Boticelli, A.R., Villani, M., Angiari, P. and Peserico, L. (1983) Meningeal Melanocytoma of Meckel's Cave Associated with Ipsilateral Ota's Nevus. *Cancer*, 51, 2304-2310.
 <a href="https://doi.org/10.1002/1097-0142(19830615)51:12<2304::AID-CNCR2820511223>3.0.CO:2-U">https://doi.org/10.1002/1097-0142(19830615)51:12<2304::AID-CNCR2820511223>3.0.CO:2-U
- [8] Moon, W.S., Kim, J.H., Lee, D.G., Choi, Y.H. and Kim, S.S. (1992) Meningeal Melanocytoma Associated with Ota's Nevus. Report of a Case. *The Korean Journal of Pathology*, **26**, 605-609.
- [9] Piercecchi-Marti, M.-D., Mohamed, H., Liprandi, A., Gambarelli, D., Grisoli, F. and Pellissier, J.-F. (2002) Intracranial Meningeal Melanocytoma Associated with Ipsilateral Nevus of Ota. *Journal of Neurosurgery*, 96, 619-623. https://doi.org/10.3171/jns.2002.96.3.0619
- [10] Rahimi-Movaghar, V. and Karimi, M. (2003) Meningeal Melanocytoma of the Brain and Oculodermal Melanocytosis (Nevus of Ota): Case Report and Literature Review. *Neurosurgery*, 59, 200-210. https://doi.org/10.1016/S0090-3019(02)01052-2
- [11] Rutten, I., Bolle, S., Kaschten, B., Stevenaert, A., Deneufbourg, J.-M. and Deprez, M. (2005) Recurrent Intracranial Melanocytoma Associated with a Nevus of Ota. *Acta Neurochirurgica*, 147, 313-315.
- [12] Hino, K., Nagane, M., Fujioka, Y. and Shiokawa, Y. (2005) Meningeal Melanocytoma Associated with Ipsilateral Nevus of Ota Presenting as Intracerebral Hemorrhage: Case Report. *Neurosurgery*, 56, 1376–1377. https://doi.org/10.1227/01.NEU.0000159716.45457.BC
- [13] Pan, H., Wang, H. and Fan, Y. (2011) Intracranial Meningeal Melanocytoma Associated with Nevus of Ota. *Journal of Clinical Neuroscience*, **18**, 1548-1550.
- [14] Wu, C., Wang, H., Shi, Q.L., Ma, H.H. and Lu, Z.F. (2011) Meningeal Melanocytoma with Nevus Fuscoceruleusophthalmomaxillaris: Report of a Case. *Chinese Journal of Pathology*, 40, 194-195.
- [15] Muñoz-Hidalgo, L., Lopez-Gines, C., Navarro, L., Callaghan, R.C., San Miguel, T., Gil-Benso, R., Quilis, V., Botella, L., Gonzalez-Darder, J. and Cerda-Nicolas, M. (2014) BRAF V600E Mutation in Two Distinct Meningeal Melanocytomas Associated with a Nevus of Ota. *Journal of Clinical Oncology*, 32, e72-e75. https://doi.org/10.1200/JCO.2013.48.8718
- [16] Chen, H., Liu, W., Zhang, S., Xu, J. and Hui, X. (2015) Cerebellar Meningeal Melanocytoma Associated with Nevus of Ota: An Extremely Rare Case.
- [17] Samadian, M., Nejad, A.M., Bakhtevari, M.H., Sabeti, S., Sharifi, G., Jabbari, R. and

- Rezaei, O. (2015) Primary Meningeal Melanocytoma in the Left Temporal Lobe Associated with Nevus Ota: A Case Report and Review of the Literature. *Journal of Neurosurgery*, **95**, 225-231.
- [18] Navas, M., Pascual, J.M., Fraga, J., Pedrosa, M., Shakur, S., Carrasco, R., Martínez, P., Manzanares, R. and de Sola, R.G. (2009) Intracranial Intermediate-Grade Meningeal Melanocytoma with Increased Cellular Proliferative Index: An Illustrative Case Associated with a Nevus of Ota. *Journal of Neuro-Oncology*, 95, 105-115. https://doi.org/10.1007/s11060-009-9907-3
- [19] Shin, D., Sinha, M., Kondziolka, D.S., Kirkwood, J.M., Rao, U.N. and Tarhini, A.A. (2015) Intermediate-Grade Meningeal Melanocytoma Associated with Nevus of Ota: A Case Report and Review of the Literature. *Melanoma Research*, 25, 273-278. https://doi.org/10.1097/CMR.000000000000163
- [20] Enriques, R. and Egbert, B. (1973) Primary Malignant Melanoma of Central Nervous System. *Archives of Pathology*, **95**, 392-395.
- [21] Sang, D.N., Albert, D.M., Sober, A.J. and McMeekin, T.O. (1977) Nevus of Ota with Contralateral Cerebral Melanoma. *Archives of Ophthalmology*, 95, 1820-1824. https://doi.org/10.1001/archopht.1977.04450100122017
- [22] Horsey, W.J., Bilbao, J.M., Nethercott, J., Myers, R. and Hoffman, H.J. (1980) University of Toronto Neurosurgical Rounds No. 2. Oculodermalmelanosis (Naevus of Ota) Complicated by Multiple Intracranial Tumors. *The Canadian Journal of Neurological Sciences*, 7, 101-107. https://doi.org/10.1017/S0317167100023477
- [23] Sagar, H.J., Ilgren, E.B. and Adams, C.B. (1983) Nevus of Ota Associated with Meningeal Melanosis and Intracranial Melanoma. Case Report. *Journal of Neurosurgery*, **58**, 280-283. https://doi.org/10.3171/jns.1983.58.2.0280
- [24] Kabuto, M., Hayashi, M., Kawano, H., Kobayashi, H., Shirasaki, N., Hirose, S., Kubota, T. and Sugihara, H. (1988) Primary Intracranial Malignant Melanoma Associated with Nevus of Ota: A Case Report. *No Shinkei Geka*, **16**, 875-880.
- [25] Hartmann, L.C., Oliver, G.F., Winkelmann, R.K., Colby, T.V., Sundt, T.M. and O'Neill, B.P. (1989) Blue Nevus and Nevus of Ota Associated with Dural Melanoma. *Cancer*, 64, 182-186. <a href="https://doi.org/10.1002/1097-0142(19890701)64:1<182::AID-CNCR2820640131>3.0">https://doi.org/10.1002/1097-0142(19890701)64:1<182::AID-CNCR2820640131>3.0
 .CO;2-P
- [26] Johnson, R.R., Wong, J.H., Awad, I.A., Kim, J.H., Bolognia, J.L. and Sawaya, R. (1999) Hemorrhagic Lesion at the Tentorial Incisura in a Patient with Facial Nevus. Neurosurgery, 45, 1216-1221.
- [27] Azar, M., Kazemi, F., Bahrami, E., Hejazian, E., Fereshtehnejad, S.-M., Ahmadi, A. and Yasari, M. (2010) Meningeal Melanomas Associated with Transforming Ota Nevus to Malignant Melanoma: A Case Report. *Medical Journal of the Islamic Republic of Iran*, 24, 163-168.
- [28] Wang, J., Guo, Z.Z., Zhang, S.G., Wang, Y.J., Wang, Y.B. and Xing, D.G. (2013) Microsurgical Treatment of Meningeal Malignant Melanoma Accompanied by Nevus of Ota: Two Case Reports and a Literature Review. *Melanoma Research*, 23, 502-504. https://doi.org/10.1097/CMR.00000000000000026
- [29] Guthikonda, B., Ahmed, O., Buckleair, L.J., Goodman, J.C., Powell, S.Z. and Yoshor, D. (2015) Primary CNS Malignant Melanoma Associated With a Contralateral Nevus of Ota in an African-American Female: Unique Case Report. Cancer and Clinical Oncology, 4.
- [30] Rades, D., Schild, S.E., Tatagiba, M., Molina, H.A. and Alberti, W. (2004) Therapy of Meningeal Melanocytomas. *Cancer*, 100, 2442-2447. https://doi.org/10.1002/cncr.20296

[31] Rodriguezy Baena, R., Gaetani, P., Danova, M., Bosi, F. and Zappoli, F. (1992) Primary Solitary Intracranial Melanoma: Case Report and Review of the Literature. *Surgical Neurology*, **38**, 26-37.



Submit or recommend next manuscript to SCIRP and we will provide best service for you:

Accepting pre-submission inquiries through Email, Facebook, LinkedIn, Twitter, etc. A wide selection of journals (inclusive of 9 subjects, more than 200 journals)

Providing 24-hour high-quality service

User-friendly online submission system

Fair and swift peer-review system

Efficient typesetting and proofreading procedure

Display of the result of downloads and visits, as well as the number of cited articles

 $Maximum\ dissemination\ of\ your\ research\ work$

Submit your manuscript at: http://papersubmission.scirp.org/

Or contact ojmn@scirp.org

