Pulmonary metastasis from gastric cancer: A case report and review of literature

Motohisa Kuwahara^{1*}, Mari Matsumoto¹, Kazuya Naritomi¹, Masae Mano¹, Daisuke Hamatake², Koji Inutsuka², Takayuki Shirakusa², Akinori Iwasaki²

¹Division of Surgery, Saiseikai Futukaichi Hospital, Fukuoka, Japan; *Corresponding Author: KHC03152@nifty.com

Received 7 July 2013; revised 5 August 2013; accepted 12 August 2013

Copyright © 2013 Motohisa Kuwahara *et al.* This is an open access article distributed under the Creative Commons Attribution License, which permits unrestricted use, distribution, and reproduction in any medium, provided the original work is properly cited.

ABSTRACT

We present a case report of a 63-year-old male who underwent lung resections for metastases originating from gastric cancer 18-year after total gastrectomy with lymphadenectomy. The gastrectomy was performed in 1994; histological examination of the original tumor revealed stage Il poorly differentiated adenocarcinoma [pT2] (MP), N0, M0]. Chest X-ray and computed tomography in 2012 showed a well-defined tumor, 9 mm in size, at the left S3 of the lung. Thoracoscopic partial resection was performed. The tumor was diagnosed as poorly differentiated carcinoma, most likely metastatic gastric adenocarcinoma. Although rarely performed, resection of pulmonary metastases from carcinoma of the stomach was done to improve the patient's chances for long-term survival.

Keywords: Gastric Cancer; Metastatic Lung Cancer; Metastasectomy

1. INTRODUCTION

Gastric cancers are associated with a higher incidence of liver metastasis, which has a low radical resectability rate. Even without disseminated or multiple liver metastasis, pulmonary metastasis typically has carcinomatous lymphangitis or carcinomatous pleuritis. In contrast, nodular lesions are rare. Surgical resection is therefore usually not indicated. We herein describe a patient with proven pulmonary metastasis of gastric carcinoma 18-year-after total gastrectomy.

2. CLINICAL SUMMARY

A 45-year-old male underwent a total gastrectomy for gastric cancer in July 1994 (**Figure 1(A)**). He had no history of drinking or smoking, and his past medical and

family histories were unremarkable. Histological examination revealed a poorly differentiated adenocarcinoma, which was classified as pT2 (MP) N0M0, stage II. Blood chemistry analyses were unremarkable, and tumor markers (*i.e.*, carcinoembryonic antigen and carbohydrate antigen 19 - 9) were all within normal limits. Following gastrectomy, the patient was asymptomatic and continued follow-up for 5 years at an out-patient clinic. Then he underwent a medical examination yearly.

In November 2011 (63 years old), chest X-ray revealed an approximately 1-cm nodular shadow in the left upper lung field. Chest computed tomography (CT) revealed a tumor 9×8 mm in size, at the subpleural portion in left S3 of the lung (Figure 1(B)). The well-defined tumor had a CT value of 60 Hounsfield Units (HU) and enhanced CT values of 210 HU after 40 seconds and 100 HU after 2 minutes. Fluorodexyglucose accumulation (maximum standardized uptake value [SUV_{max}] = 2.8) of was shown on fluorodexyglucose positron emission tomography (FDG-PET) (Figure 1(C)). Fiberscopic evaluation of the upper intestine and total colon found no abnormalities. Initially, we thought that the lung tumor was either primary or metastatic lung cancer. Surgery was indicated, even for pulmonary metastases, because there was no evidence of recurrence at extrapulmonary sites, such as the primary site or the liver, by FDG-PET.

The tumors in the left lung were resected thoracoscopically, and were well defined and red in color (**Figure 1(D)**).

Histologically, the tumor consisted of solidly grown eosinophilic polygonal cells (**Figure 2(A)**), and had the following immunostaining properties: cytokeratin (CK) 7-negative, TTF-1-negative and CK 20-weakly positive (**Figures 2(B)** and (**C)**). The tumor was diagnosed as poorly differentiated carcinoma, most likely metastatic adenocarcinoma, accorded with the previous gastric cancer from the pathological report.

The patient was discharged 10 days after partial resection without any unusual events. After pulmonary resec-

²Departement of Chest Surgery, Fukuoka University Hospital, Fukuoka, Japan

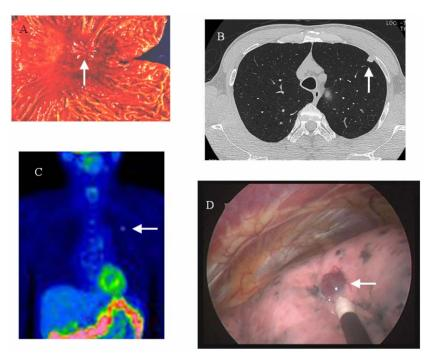

Figure 1. (A) Resected specimen of gastric cancer. (B) Chest CT showed a tumor 9 \times 8 mm in size at the subpleural portion in the left S3 of the lung. The well-defined tumor had a CT value of 60 Hounsfield Units. (C) FDG accumulation was shown by PET (SUV_{max} = 2.8). (D) Thoracoscopic findings showed that the tumor was well defined and red in color.

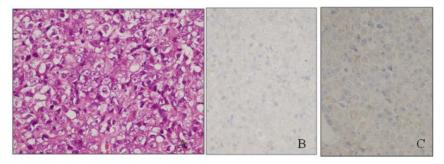

Figure 2. (A) Histological findings of poorly differentiated carcinoma of the left lung (hematoxylin and eosin staining). (B) Immunohistological findings of TTF-1 immunostaining. (C) Immunohistological findings of CK 20 immunostaining.

tion, we provided follow-up care at our out-patient clinic for 15 months. There were not new nodules on chest CT, and fiberscopic evaluation found no abnormalities in the upper intestine or total colon. Based on the clinical course and pathological-futures, we concluded that the patient had pulmonary metastasis of gastric carcinoma 18 years after total gastrectomy for gastric cancer.

3. DISCUSSION

Based on autopsy results, the incidence of pulmonary metastatic lung cancer from gastric cancer has been reported at 49.6% [1]. Surgical resection is rarely indicated for recurrent or metastatic gastric cancer because it tends

to occur at multiple sites and shows aggressive biological behaviors [2]. It is reasonable to assume that the lung metastases in these case were from the stomach because there were multiple, small lung lesions, unlike the single location of their gastric neoplasm. In our case, the tumor was well defined and round and there was a subpleural portion. The tumor was not stained by TTF-1 for pulmonary tumor maker. We therefore thought that the pulmonary tumor was a metastatic lung cancer.

The patient was asymptomatic and had no recognizable neoplasm by gastrointestinal fiberscope findings, chest and abdominal CT, or FDG-PET findings between the perioperative period and 15 month follow-up. No new lesions have arisen at any pulmonary or another sites.

Table 1. Characteristics of cases of pulmonary metastasectomy for gastric cancer.

Author	Year	Age	Sex	Histology	Stomach	pTNM	DFI	Type of Resection	Outcome
Kanemitsu ⁴⁾	1998	63	Male	Differentiated	Total	T2N2M0	22	Lobectomy	Dead; 23
		53	Male	Differentiated	Total	T3N2M0	39	Lobectomy	Dead; 45
		66	Male	Differentiated	Total	T3N2M0	48	Lobectomy	Dead; 10
		70	Male	Differentiated	Total	T2N2M0	19	Lobectomy	Dead; 19
Nakahashi ⁵⁾	2004	61	Male	Moderately differ.	Total	T3N1M0	24	RML	Alive; 84
Nakayama ⁶⁾	2008	62	Male	Moderately differ.	Distal	T2N1M0	38	RML	
							48	LLL	Alive; 65
Tanai ⁷⁾	2010	61	Male	Well differ.	Distal	T3N1M0	17	Wedge	Alive; 65
Hanyu ⁸⁾	2010	51	Female	Moderately differ.	Total	T4N2M0	85	RML	Alive; 19
Ours	2012	63	Male	Poorly differ.	Total	T2N0M0	212	Wedge	Alive; 18

Abbreviations: DFI: disease free interval differ.: differentiated carcinoma, RML: right middle lobe lobectomy, LLL: left lower lobe lobectomy.

The tumors were weakly positive for CK 20, a gastrointestinal maker. A combination of TTF-1⁻CK20⁺ was highly significantly associated with adenocarcinoma of gastrointestinal origin [3]. The sensitivity and specificity of this combination of immunomarkers for a metastatic adenocarcinoma from gastrointestinal tract were 79% and 100%. He had past history of resected gastric cancer. The tumor accorded with the previous gastric cancer from the pathological report, was diagnosed as poorly differentiated carcinoma, most likely metastatic gastric adenocarcinoma.

Surgical resectable solitary metastasis only occurs in 0.1% in patients who have undergone curative resection for gastric cancer [4]. By the end of 20th century, the time interval to recurrence following pulmonary resection ranged from 6 to 36 months, all the median survival after recurrence was 24.3 months. Several cases of resection of solitary pulmonary metastasis from gastric cancer have been reported (**Table 1**) [4-8]. In recent years, advances in anesthesia and thoracotomy procedure have improved survival, and improvements in high-resolution CT and FDG-PET have increased detection. Carefully selected patients have good chance of successful pulmonary metastasectomy for gastric cancer.

4. CONCLUSION

In summary, we describe a case of pulmonary metastases from gastric carcinoma that was treated with surgical resection. At least empirically, surgery may be considered a treatment of choice to improve the long-term survival in such patients.

REFERENCES

 Ishii, T., Ikegami, N., Hosoda, Y., Koide, O. and Kaneko, M. (1981) The biological behavior of gastric cancer. *The* *Journal of Pathology*, **134**, 97-115. doi:10.1002/path.1711340202

- [2] Lee, H., Chen, F., Lo, C., Wang, C., Lo, W. and Luh, S. (2010) Metastasis of gastric carcinoma to the thyroid and lung: A case report and review of literature. *Journal of Zhejiang University—Science B*, 11, 542-546. doi:10.1631/jzus.B0900378
- [3] Su, Y., Hsu, Y. and Chai, C. (2006) Role of TTF-1, CK20, and CK7 immunohistochemistry for diagnosis of primary and secondary lung adenocarcinoma. *Kaohsiung Journal of Medical Sciences*, **22**, 14-19. doi:10.1016/S1607-551X(09)70214-1
- [4] Kanemitsu, Y., Kondo, H., Katai, H., et al. (1998) Surgical resection of pulmonary metastases from gastric cancer. Journal of Surgical Oncology, 69, 147-159. doi:10.1002/(SICI)1096-9098(199811)69:3<147::AID-JS O5>3.0.CO:2-H
- [5] Nakahashi, C., Kinoshita, T., Konishi, M., et al. (2004) Long-term survival achieved by repeated resection of metachronous pulmonary and adrenal metastases of afetoprotein-producing gastric cancer: Report of a case. Surgery Today, 34, 784-787. doi:10.1007/s00595-004-2796-3
- [6] Nakayama, H., Ichinose, S., Kato, Y., Ito, H., Masui, K. and Kameda, Y. (2008) Long-term survival after a surgical resection of pulmonary metastases from gastric cancer: Report of a case. *Surgery Today*, 38, 150-153. doi:10.1007/s00595-007-3577-6
- [7] Tanai, C., Hamaguchi, T., Watanabe, S., Katai, H., To-chigi, N. and Shimada, Y. (2010) A case of long-term survival after surgical resection of solitary pulmonary metastasis from gastric cancer. *Japanese Journal of Clinical Oncology*, 40, 85-89. doi:10.1093/jjco/hyp098
- [8] Hanyu, T., Kanda, T., Matsuki, A., et al. (2010) Endobronchial metastasis from adenocarcinoma of gastric cardia 7 years after potentially curable resection. World Journal of Gastrointestinal Surgery, 2, 270-274. doi:10.4240/wjgs.v2.i8.270